**Axis Scientific Mini Torso**

**A-104264 & A-108838**

## Anterior View



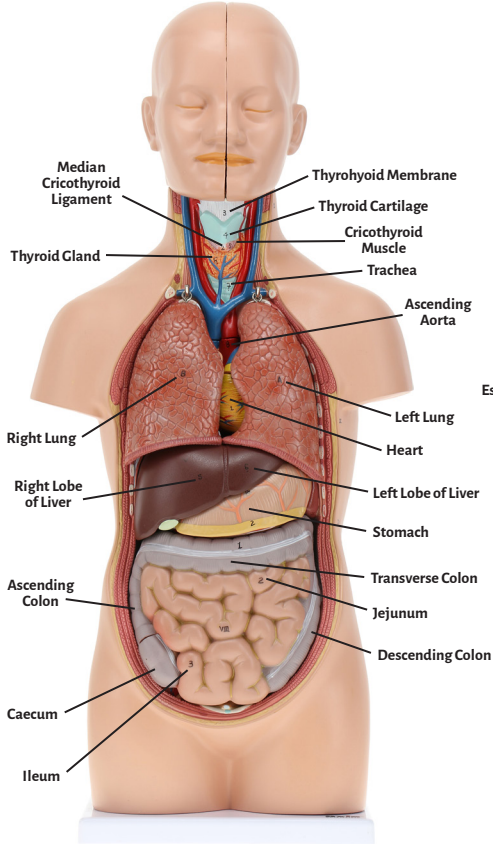

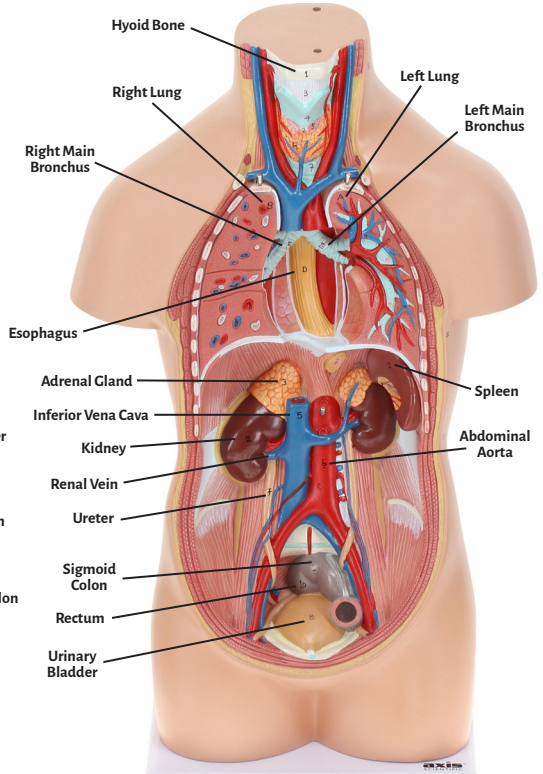

### Anterior View Large & Small Intestines



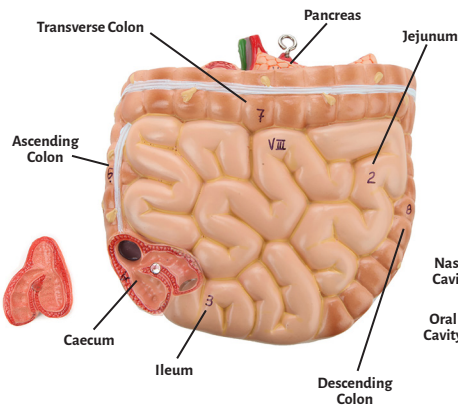

### Lateral View Cranium, Brain, Spine

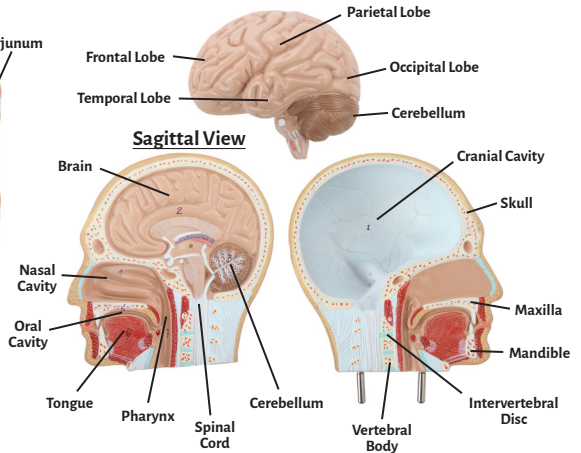

**Posterior View**

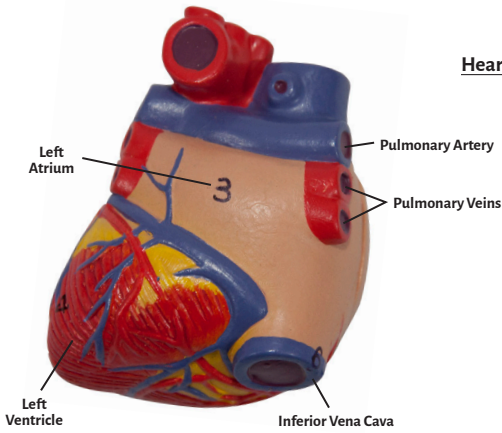

**Anterior View**

**Heart**



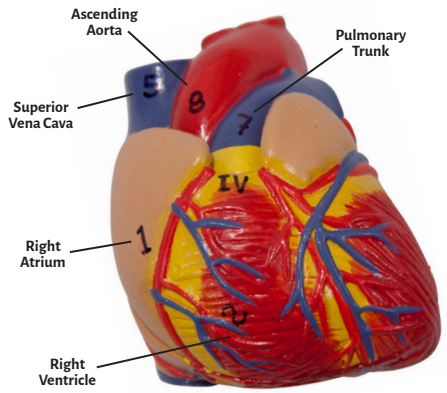

**Inferior View  
Liver**



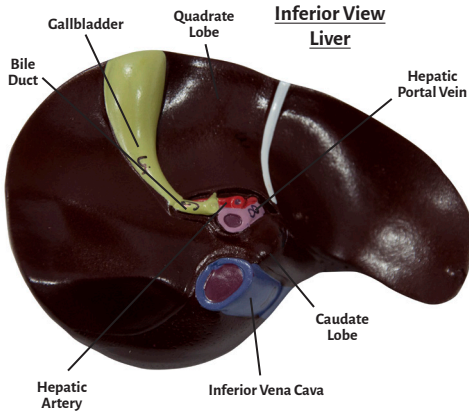

**Anterior View  
Stomach**



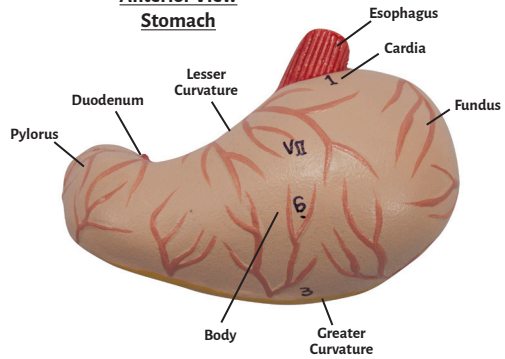

**Sagittal View  
(Male)\***



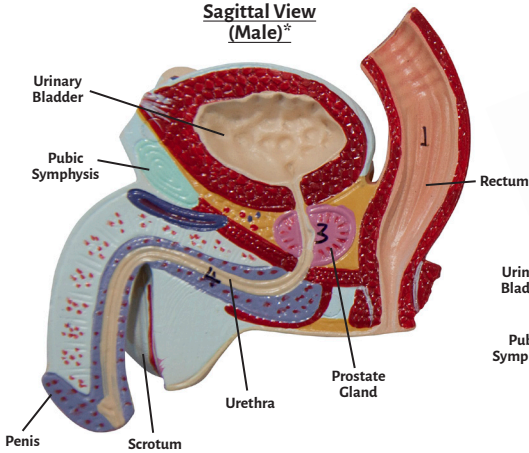

**Sagittal View  
(Female)\***



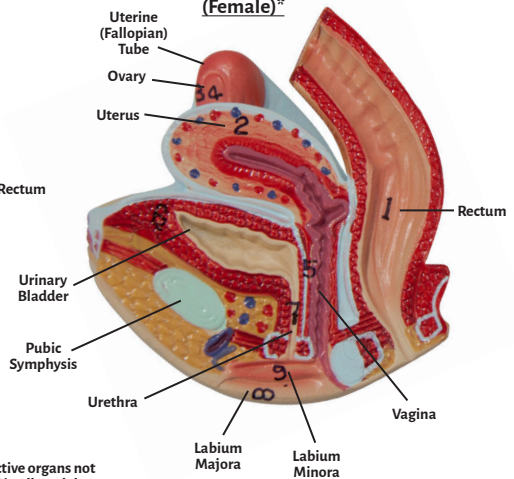

\*Reproductive organs not included in all models



### Torso & Open Torso

Abdominal Aorta  
Adrenal Gland  
Ascending Aorta  
Ascending Colon  
Caecum  
Cricothyroid Muscle  
Descending Colon  
Esophagus  
Heart  
Hyoid Bone  
Ileum  
Inferior Vena Cava  
Jejunum  
Kidney  
Left Atrium  
Left Lobe of Liver  
Left Lung  
Left Main Bronchus  
Left Ventricle  
Median Cricothyroid Ligament  
Rectum  
Renal Vein  
Right Lobe of Liver  
Right Main Bronchus  
Right Lung  
Sigmoid Colon  
Spleen  
Stomach  
Thyroid Cartilage  
Thyroid Gland  
Trachea  
Transverse Colon  
Thyrohyoid Membrane  
Ureter  
Urinary Bladder

### Intestines & Pancreas

Appendix  
Ascending Colon  
Caecum  
Descending Colon  
Ileum  
Jejunum  
Pancreas  
Transverse Colon

### Cranium, Brain, Spine

Brain  
Cerebellum  
Cranial Cavity  
Frontal Lobe  
Intervertebral Disc  
Mandible  
Maxilla  
Occipital Lobe  
Oral Cavity  
Nasal Cavity  
Parietal Lobe  
Pharynx  
Skull  
Spinal Cord  
Temporal Lobe  
Tongue  
Vertebral Body

### Liver

Bile Duct  
Caudate Lobe  
Gallbladder  
Hepatic Artery  
Hepatic Portal Vein  
Inferior Vena Cava  
Quadrate Lobe

### Heart

Ascending Aorta  
Inferior Vena Cava  
Right Atrium  
Right Ventricle  
Superior Vena Cava  
Pulmonary Artery  
Pulmonary Trunk  
Pulmonary Veins

### Stomach

Body  
Cardia  
Duodenum  
Esophagus  
Fundus  
Greater Curvature  
Lesser Curvature  
Pylorus

### Sagittal View (Male)

Epididymis  
Penis  
Prostate Gland  
Pubic Symphysis  
Rectum  
Scrotum  
Seminal Vesicle  
Testis  
Urethra  
Urinary Bladder  
Vas Deferens

### Sagittal View (Female)

Labium Majora  
Labium Minora  
Ovary  
Pubic Symphysis  
Rectum  
Urethra  
Urinary Bladder  
Uterine (Fallopian) Tube  
Uterus  
Vagina

