Axis Scientific Miniature Painted Human Skeleton

A-105170/ A-111579





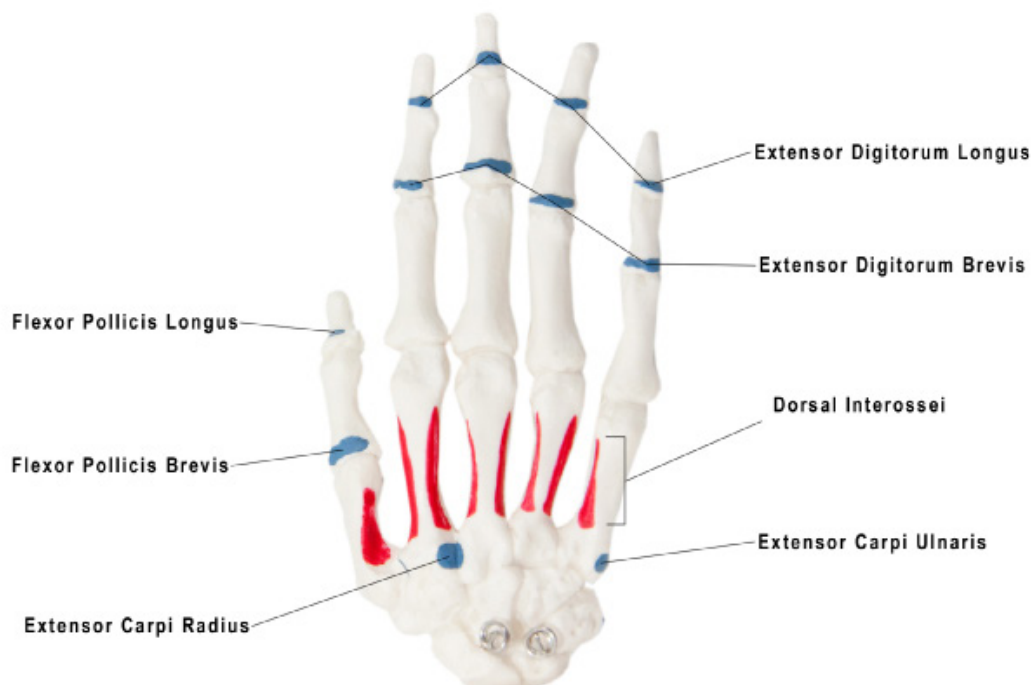

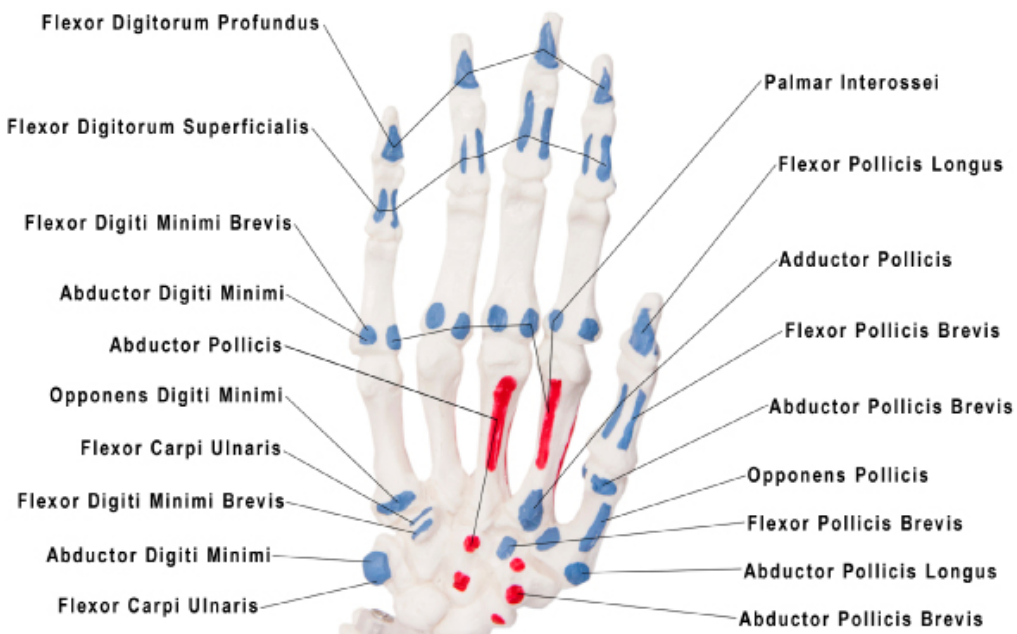

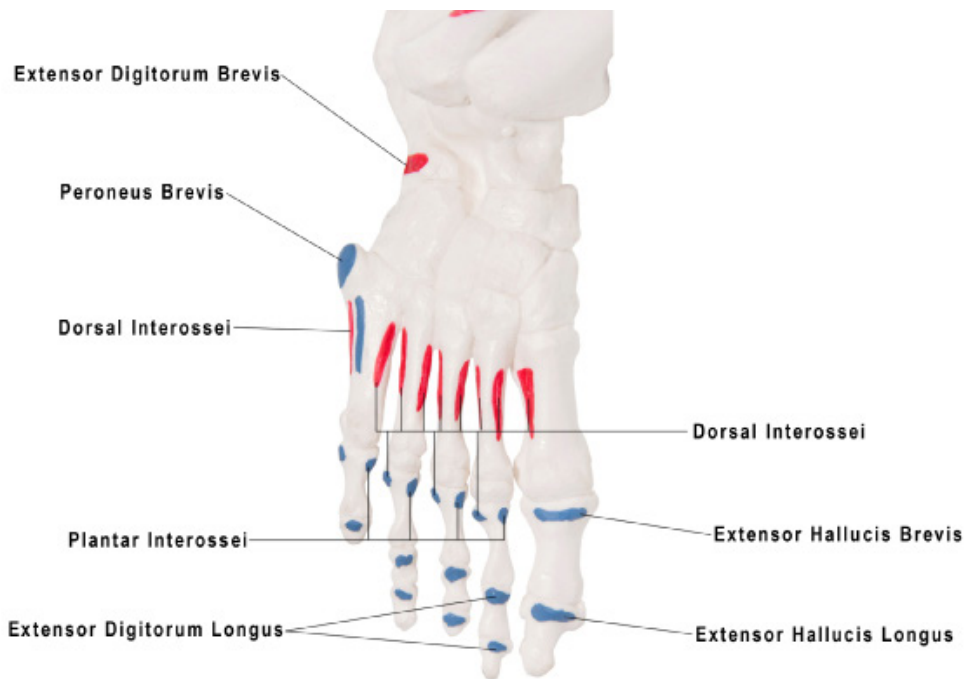

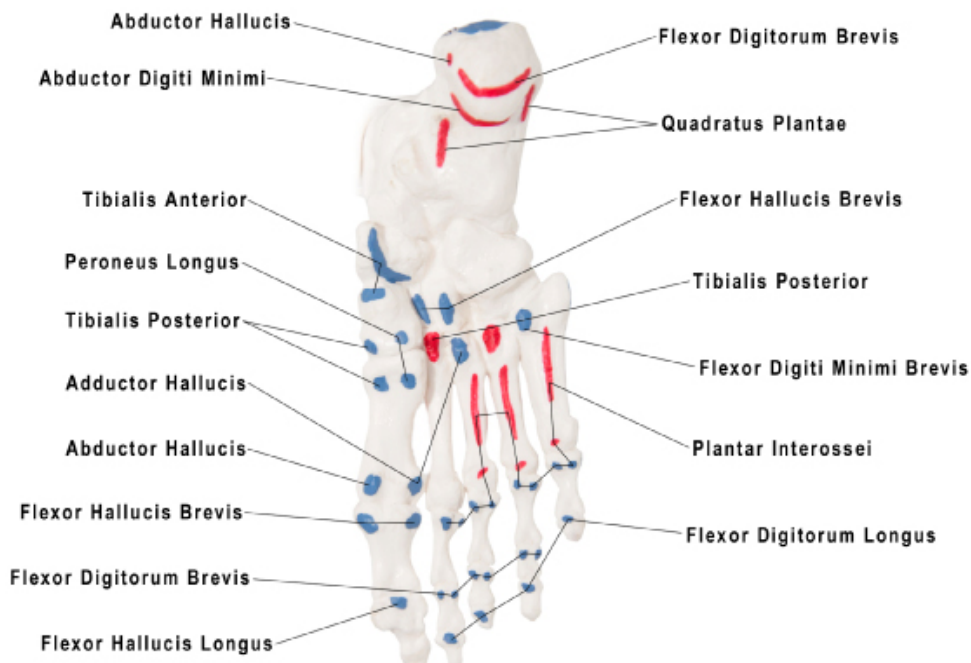

HAND

Dorsal

Flexor Pollicis Longus
Flexor Pollicis Brevis
Extensor Carpi Radius
Extensor Digitorum Longus
Extensor Digitorum Brevis
Dorsal Interosseous
Extensor Carpi Ulnaris

Palmar

Flexor Digitorum Profundus
Flexor Digitorum Superficialis
Flexor Digiti Minimi Brevis
Abductor Digiti Minimi
Abductor Pollicis
Opponens Digiti Minimi
Flexor Carpi Ulnaris
Flexor Digiti Minimi Brevis
Abductor Digiti Minimi
Flexor Carpi Ulnaris
Palmar Interossei
Flexor Pollicis Longus
Abductor Pollicis
Flexor Pollicis Brevis
Abductor Pollicis Brevis
Opponens Pollicis
Flexor Pollicis Brevis
Abductor Pollicis Longus
Abductor Pollicis Brevis

FOOT

Dorsal

Extensor Digitorum Brevis
Peroneus Brevis
Dorsal Interossei
Plantar Interossei
Extensor Digitorum Longus
Extensor Hallucis Longus
Extensor Hallucis Brevis

Plantar

Abductor Hallucis
Abductor Digiti Minimi
Tibialis Anterior
Peroneus Longus
Tibialis Posterior
Adductor Hallucis
Abductor Hallucis
Flexor Hallucis Brevis
Flexor Digitorum Brevis
Flexor Hallucis Longus
Flexor Digitorum Brevis
Quadratus Plantae
Flexor Hallucis Brevis
Tibialis Posterior
Flexor Digiti Minimi Brevis
Plantar Interossei
Flexor Digitorum Longus

FACIAL MUSCLES

Orbicularis Oculi
Zygomaticus Major
Levator Anguli Oris
Buccinator
Depressor Anguli Oris
Procerus
Levator Labii Superioris
Nasalis
Orbicularis Oris
Mentalis
Depressor Labii Inferioris







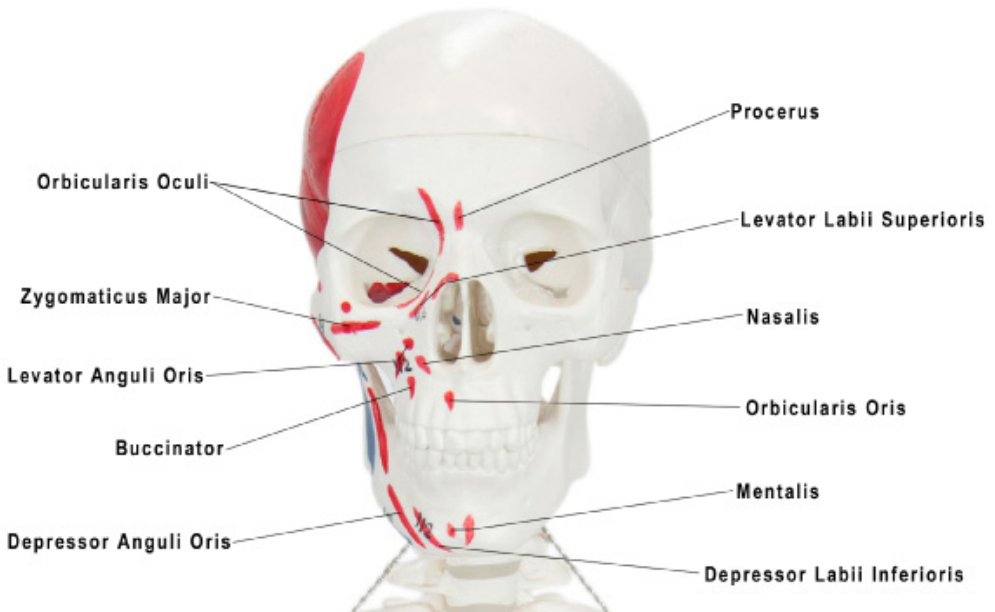

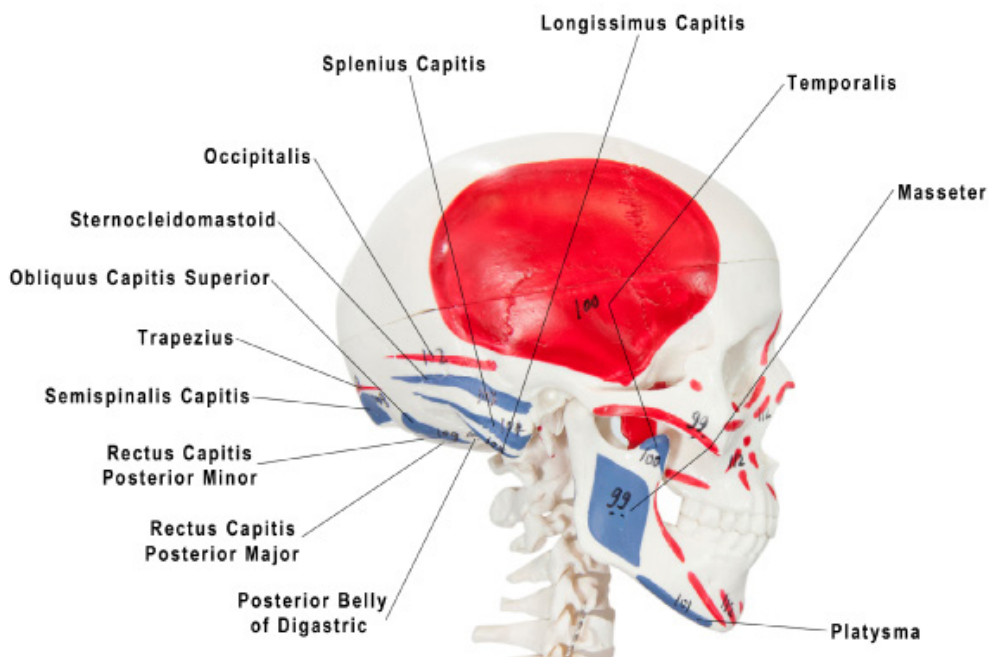

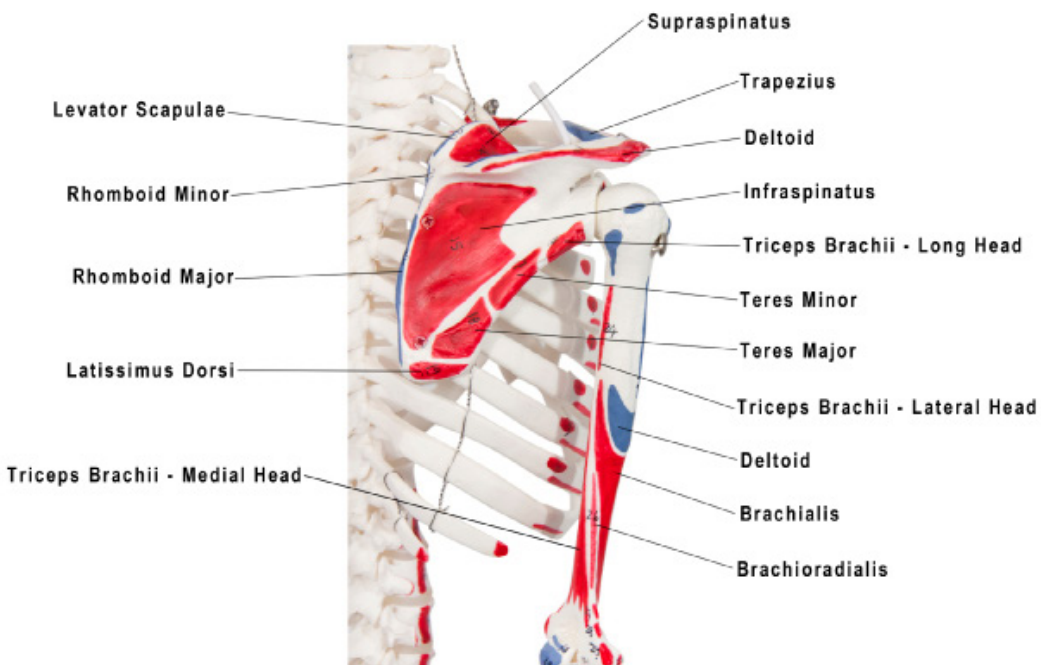

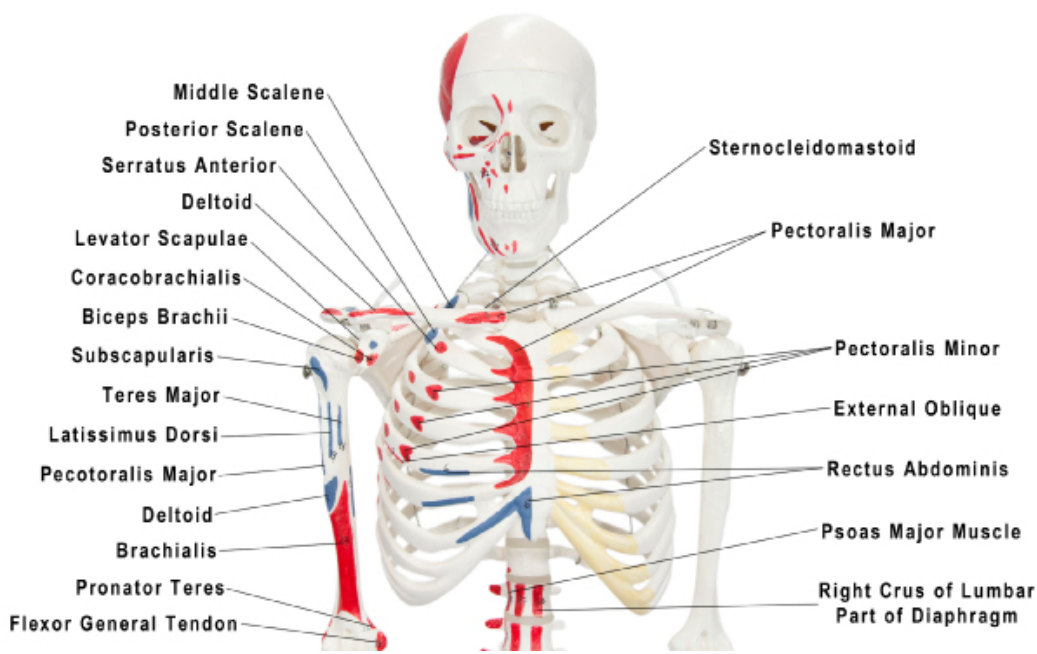

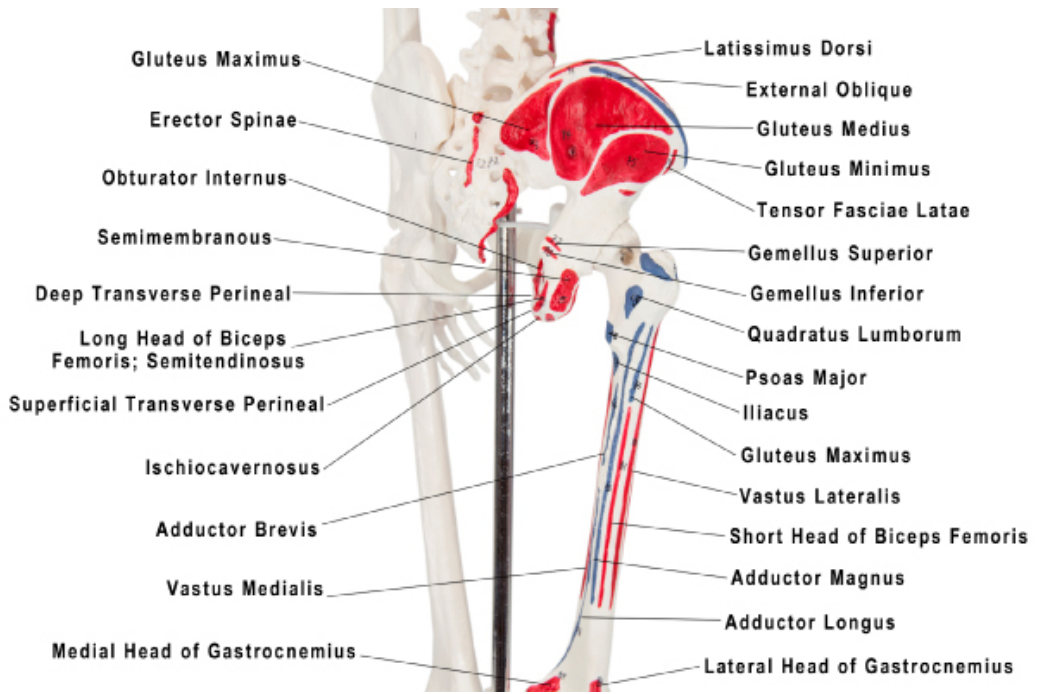

Flexor Digitorum Superficialis

Flexor Digitorum Profundus

Flexor Pollicis Longus

Pronator Quadratus

Brachioradialis



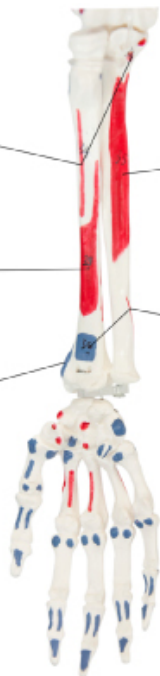

Triceps Brachii

Extensor Carpi Radialis Longus

Flexor Pollicis Longus

Extensor Carpi Radialis Brevis

Extensor Pollicis Brevis

Extensor General Tendon

Flexor Carpi Ulnaris

Anconeus

Extensor Pollicis Longus

Pronator Teres

Supinator

Abductor Pollicis Longus

Extensor Indicis







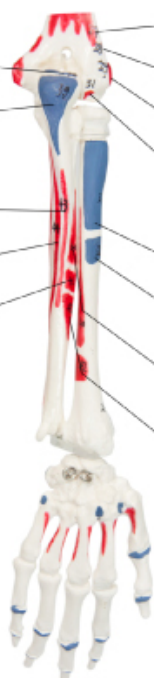

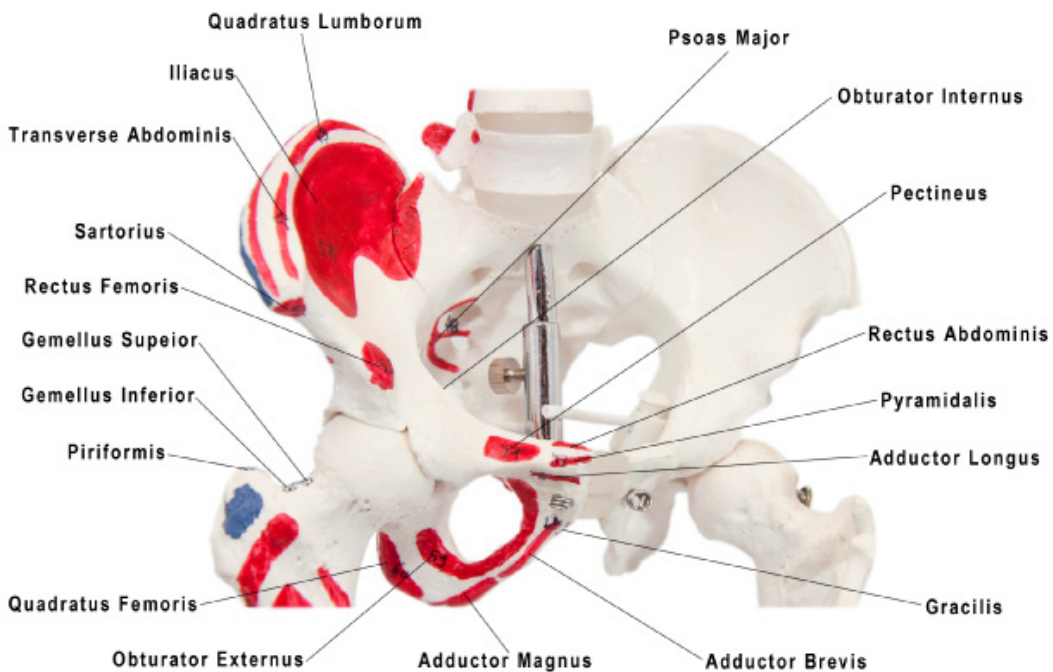

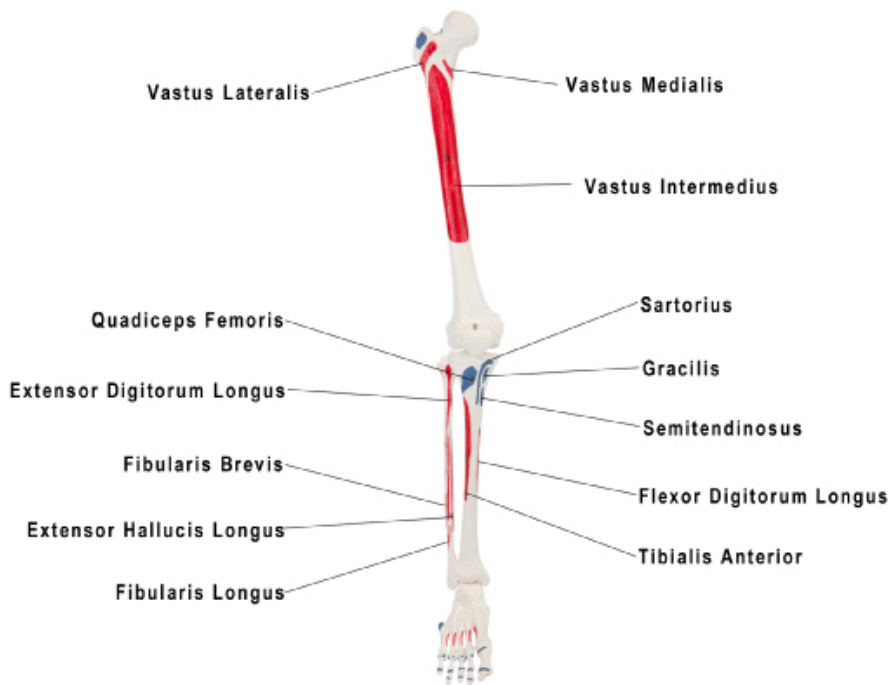

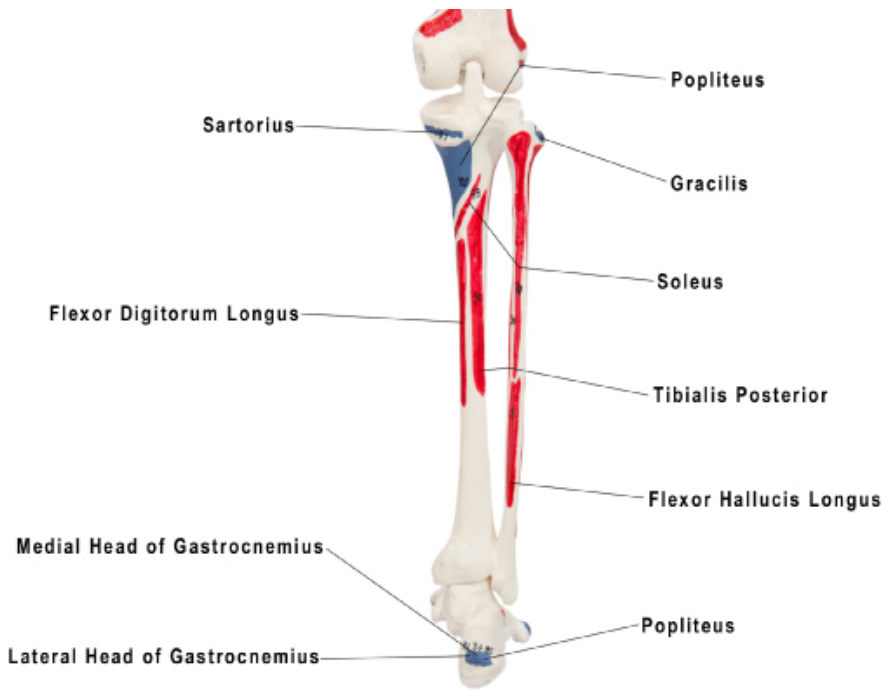

KEY:

Red Markings = Muscle Origin Points

Blue Markings = Muscle Insertion Points

1. Pectoralis Major Muscle
2. Pectoralis Minor Muscle
3. Serratus Anterior Muscle
4. Middle Scalene Muscle
5. Posterior Scalene Muscle
6. Rectus Abdominis Muscle
7. External Oblique Muscle
8. Sternocleidomastoid Muscle
9. Trapezius Muscle
10. Deltoid Muscle
11. Levator Scapulae Muscle
12. Biceps Brachii Muscle
13. Coracobrachialis Muscle
14. Supraspinatus Muscle
15. Infraspinatus Muscle
16. Triceps Brachii Muscle - Long Head
17. Teres Minor Muscle
18. Teres Major Muscle
19. Latissimus Dorsi Muscle
20. Levator Scapulae Muscle
21. Rhomboid Minor Muscle
22. Rhomboid Major Muscle
23. Brachialis Muscle
24. Triceps Brachii Muscle - Lateral Head
25. Triceps Brachii Muscle - Medial Head
26. Brachioradialis Muscle
27. Extensor Carpi Radialis Longus Muscle
28. Extensor Carpi Radialis Brevis Muscle
29. Extensor General Tendon
30. Supinator Muscle
31. Anconeus Muscle
32. Pronator Teres Muscle
33. Flexor General Tendon
34. Flexor Digitorum Superficialis Muscle
35. Flexor Digitorum Profundus Muscle
36. Pronator Quadratus Muscle
37. Supinator Muscle
38. Triceps Brachii Muscle
39. Flexor Pollicis Longus Muscle
40. Abductor Pollicis Longus Muscle
41. Extensor Pollicis Longus Muscle
42. Extensor Indicis Muscle
43. Extensor Pollicis Brevis Muscle
44. Flexor Carpi Ulnaris Muscle
45. Extensor Carpi Ulnaris Muscle
46. Left Crus of Lumbar Part of Diaphragm
47. Right Crus of Lumbar Part of Diaphragm
48. Psoas Major Muscle
49. Quadratus Lumborum Muscle
50. Transverse Abdominis Muscle
51. Sartorius Muscle
52. Rectus Femoris Muscle
53. Iliacus Muscle
54. Pectineus Muscle
55. Obturator Internus Muscle
56. Rectus Abdominis Muscle
57. Pyramidalis Muscle
58. Adductor Longus Muscle
59. Obturator Externus Muscle
60. Quadratus Femoris Muscle
61. Semimembranosus Muscle
62. Long Head of Biceps Femoris Muscle; Semitendinosus Muscle
63. Adductor Magnus Muscle
64. Adductor Brevis Muscle
65. Gracilis Muscle
66. Ischiocavernosus Muscle
67. Deep Transverse Perineal Muscle
68. Superficial Transverse Perineal Muscle
69. Internal Oblique Muscle
70. External Oblique Muscle
71. Latissimus Dorsi Muscle
72. Erector Spinae Muscle

73. Gluteus Maximus Muscle
74. Gluteus Medius Muscle
75. Gluteus Minimus Muscle
76. Tensor Fasciae Latae Muscle
77. Gemellus Superior Muscle
78. Gemellus Inferior Muscle
79. Vastus Intermedius Muscle
80. Vastus Lateralis Muscle
81. Short Head of Biceps Femoris Muscle
82. Vastus Medialis Muscle
83. Medial Head of Gastrocnemius Muscle
84. Lateral Head of Gastrocnemius Muscle
85. Popliteus Muscle
86. Quadriceps Femoris Muscle
87. Semitendinosus Muscle
88. Soleus Muscle
89. Flexor Digitorum Longus Muscle
90. Tibialis Posterior Muscle
91. Flexor Hallucis Longus Muscle
92. Fibularis Brevis Muscle
93. Fibularis Longus Muscle
94. Extensor Digitorum Longus
95. 3rd Fibularis Muscle
96. Extensor Hallucis Longus Muscle
97. Tibialis Anterior Muscle
98. Piriformis Muscle
99. Masseter Muscle
100. Temporalis Muscle
101. Platysma
102. Occipitalis Muscle
103. Sternocleidomastoid Muscle
104. Splenius Capitis Muscle
105. Longissimus Capitis Muscle
106. Posterior Belly of Digastric Muscle
107. Trapezius Muscle
108. Semispinalis Capitis Muscle
109. Obliquus Capitis Superior Muscle
110. Rectus Capitis Posterior Major Muscle
111. Rectus Capitis Posterior Minor Muscle