Axis Scientific Painted and Numbered 3-Part Life-Size Human Skull

A-105177



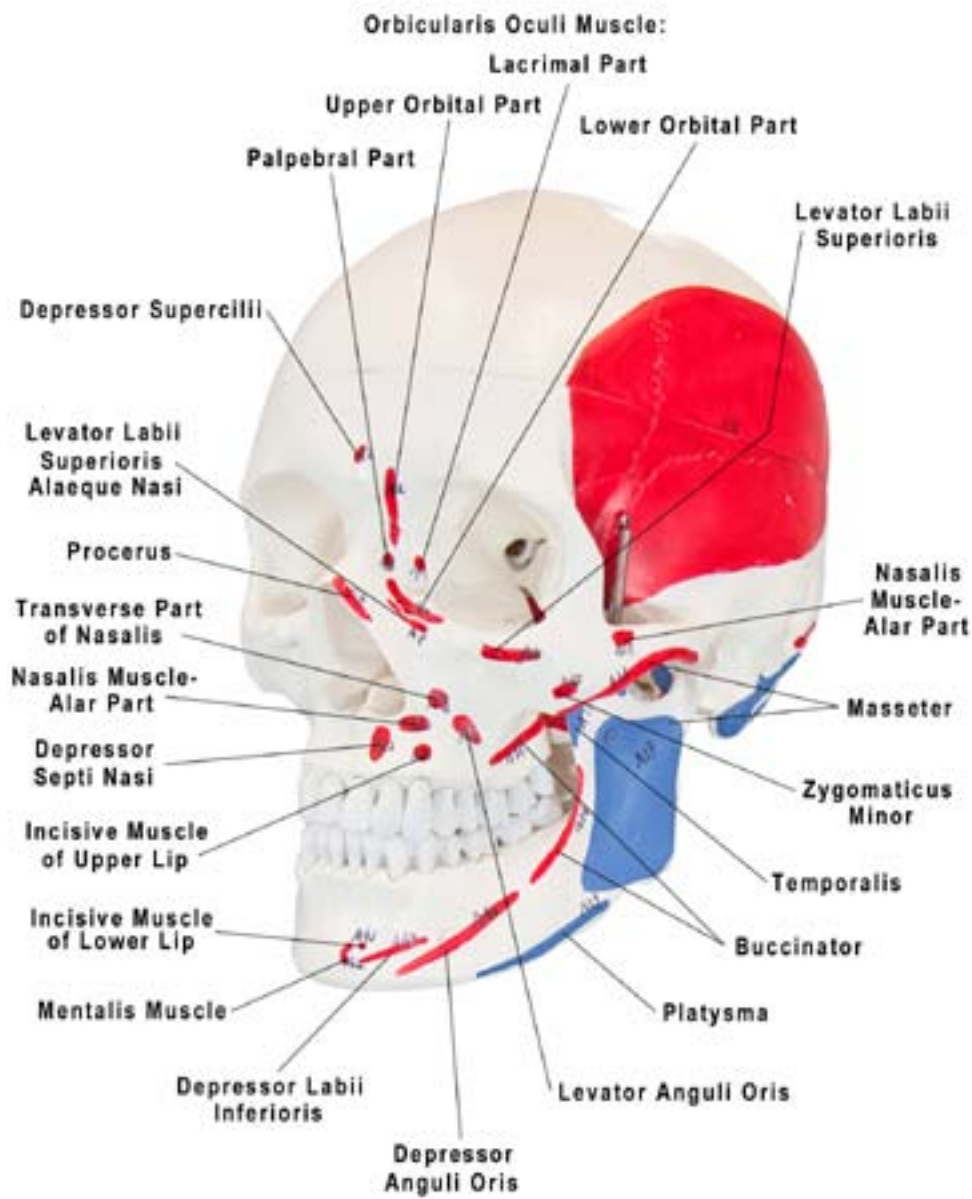

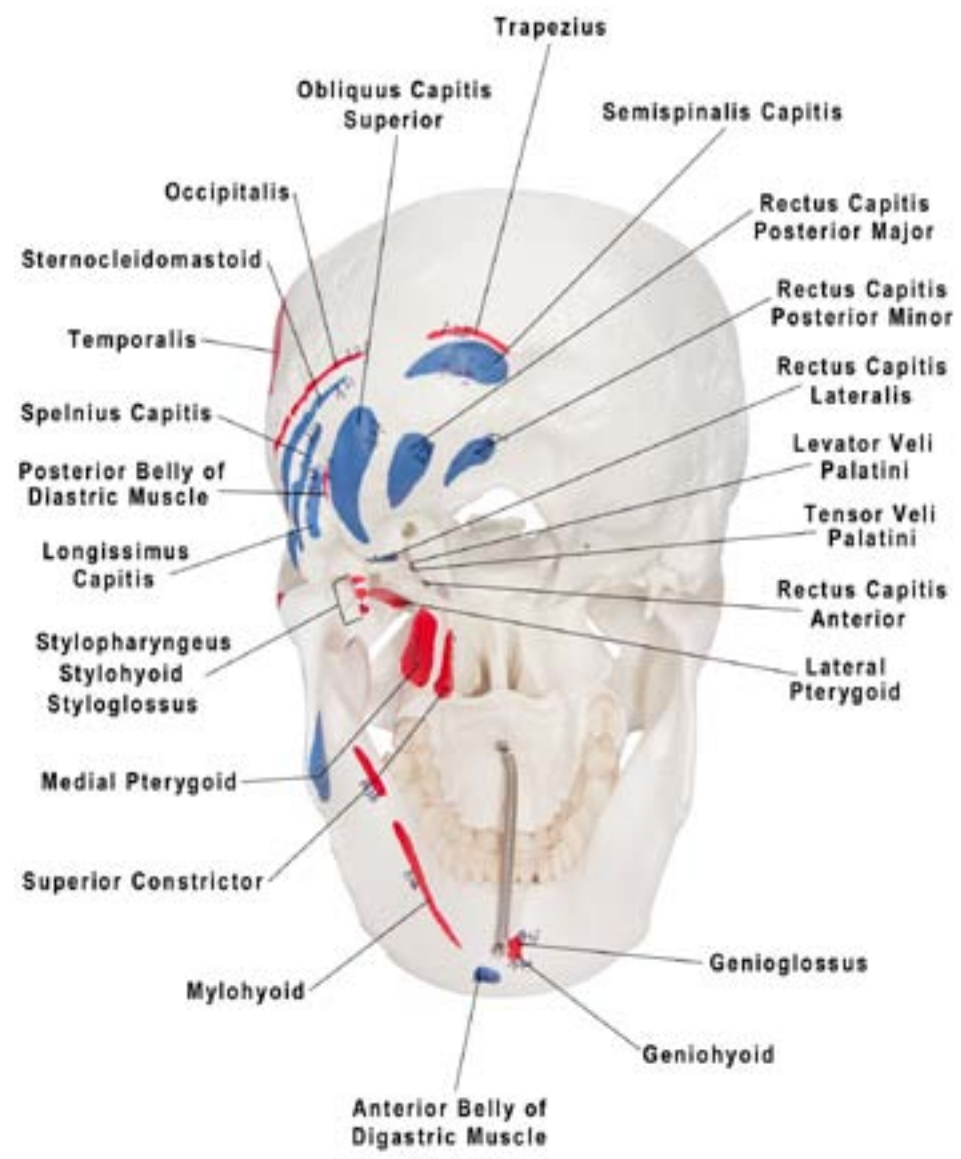

- A1. Depressor Supercilii Muscle
- A2. Orbicularis Oculi Muscle - Upper Orbital Part
- A3. Orbicularis Oculi Muscle - Palpebral Part
- A4. Orbicularis Oculi Muscle - Lacrimal Part
- A5. Orbicularis Oculi Muscle - Lower Orbital Part
- A6. Procerus Muscle
- A7. Levator Labii Superioris Alaeque Nasi Muscle
- A8. Levator Labii Superioris Muscle
- A9. Transverse Part of Nasalis Muscle
- A10. Nasalis Muscle - Alar Part
- A11. Levator Anguli Oris Muscle
- A12. Depressor Septi Nasi Muscle
- A13. Incisive Muscle of Upper Lip
- A14. Buccinator Muscle
- A15. Zygomaticus Minor Muscle
- A16. Zygomaticus Major Muscle
- A17. Masseter Muscle
- A18. Temporalis Muscle
- A19. Platysma
- A20. Occipitalis Muscle
- A21. Sternocleidomastoid Muscle
- A22. Splenius Capitis Muscle
- A23. Longissimus Capitis Muscle
- A24. Posterior Belly of Digastric Muscle
- A25. Trapezius Muscle
- A26. Semispinalis Capitis Muscle
- A27. Obliquus Capitis Superior Muscle
- A28. Rectus Capitis Posterior Major Muscle
- A29. Rectus Capitis Posterior Minor Muscle
- A30. Rectus Capitis Lateralis Muscle
- A31. Stylopharyngeus Muscle
- A32. Stylohyoid Muscle
- A33. Styloglossus Muscle
- A34. Levator Veli Palatini Muscle
- A35. Tensor Veli Palatini Muscle
- A36. Rectus Capitis Anterior Muscle
- A37. Longus Capitis Muscle
- A38. Superior Constrictor Muscle
- A39. Medial Pterygoid Muscle
- A40. Lateral Pterygoid Muscle
- A41. Incisive Muscle of Lower Lip
- A42. Mentalis Muscle
- A43. Depressor Labii Inferioris Muscle
- A44. Depressor Anguli Oris Muscle
- A45. Anterior Belly of Digastric Muscle
- A46. Geniohyoid Muscle
- A47. Genioglossus Muscle
- A48. Mylohyoid Muscle

