**Axis Scientific 6-Part Female Skeletal Pelvis With Organs**

**A-105190**



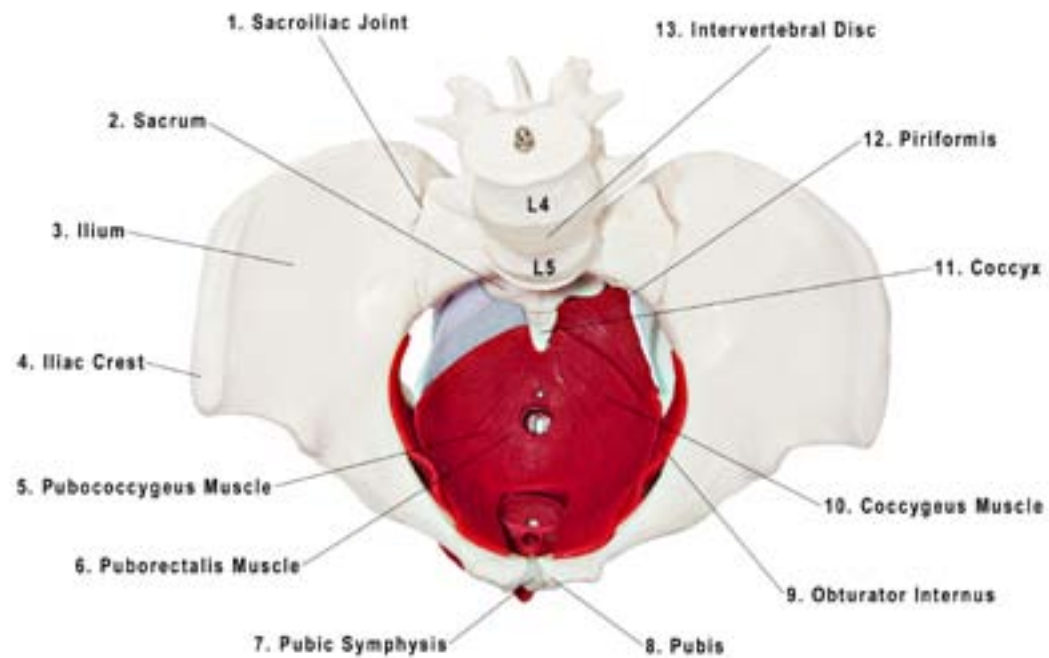

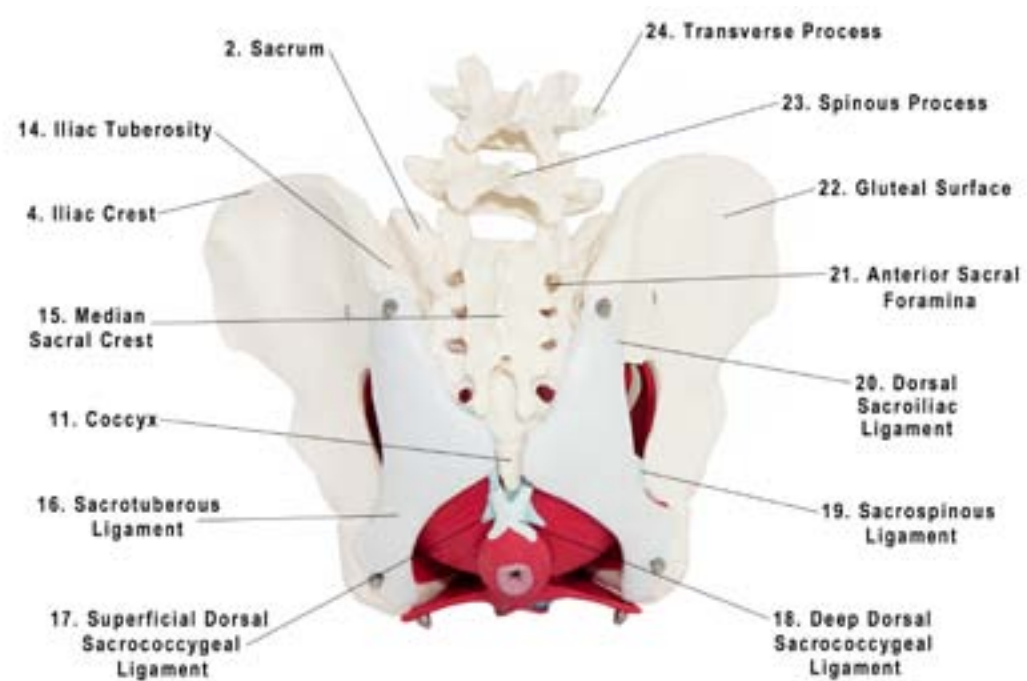

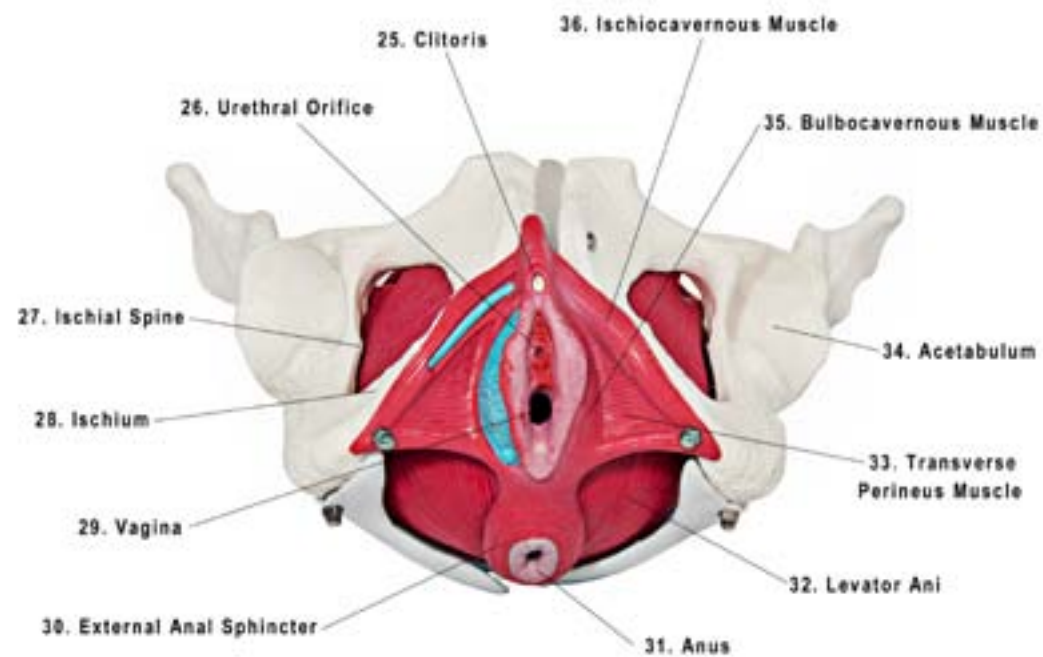

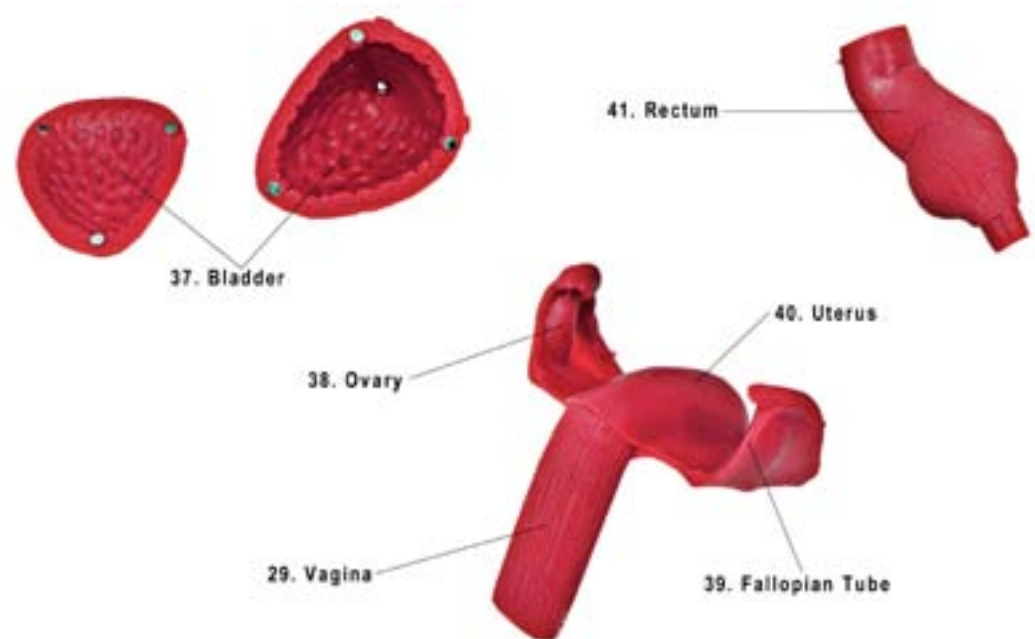

1. Sacroiliac Joint
2. Sacrum
3. Ilium
4. Iliac Crest
5. Pubococcygeus Muscle
6. Puborectalis Muscle
7. Pubic Symphysis
8. Pubis
9. Obturator Internus
10. Coccygeus Muscle
11. Coccyx
12. Piriformis
13. Intervertebral Disc
14. Iliac Tuberosity
15. Median Sacral Crest
16. Sacrotuberous Ligament
17. Superficial Dorsal  
Sacrococcygeal Ligament
18. Deep Dorsal Sacrococcygeal  
Ligament
19. Sacrospinous Ligament
20. Dorsal Sacroiliac Ligament
21. Anterior Sacral Foramina
22. Gluteal Surface
23. Spinous Process
24. Transverse Process
25. Clitoris
26. Urethral Orifice
27. Ischial Spine
28. Ischium
29. Vagina
30. External Anal Sphincter
31. Anus
32. Levator Ani
33. Transverse Perineal Muscle
34. Acetabulum
35. Bulbocavernous Muscle
36. Ischiocavernous Muscle
37. Bladder
38. Ovary
39. Fallopian Tube
40. Uterus
41. Rectum