**Axis Scientific 5th Cervical Vertebra**

**A-105191**



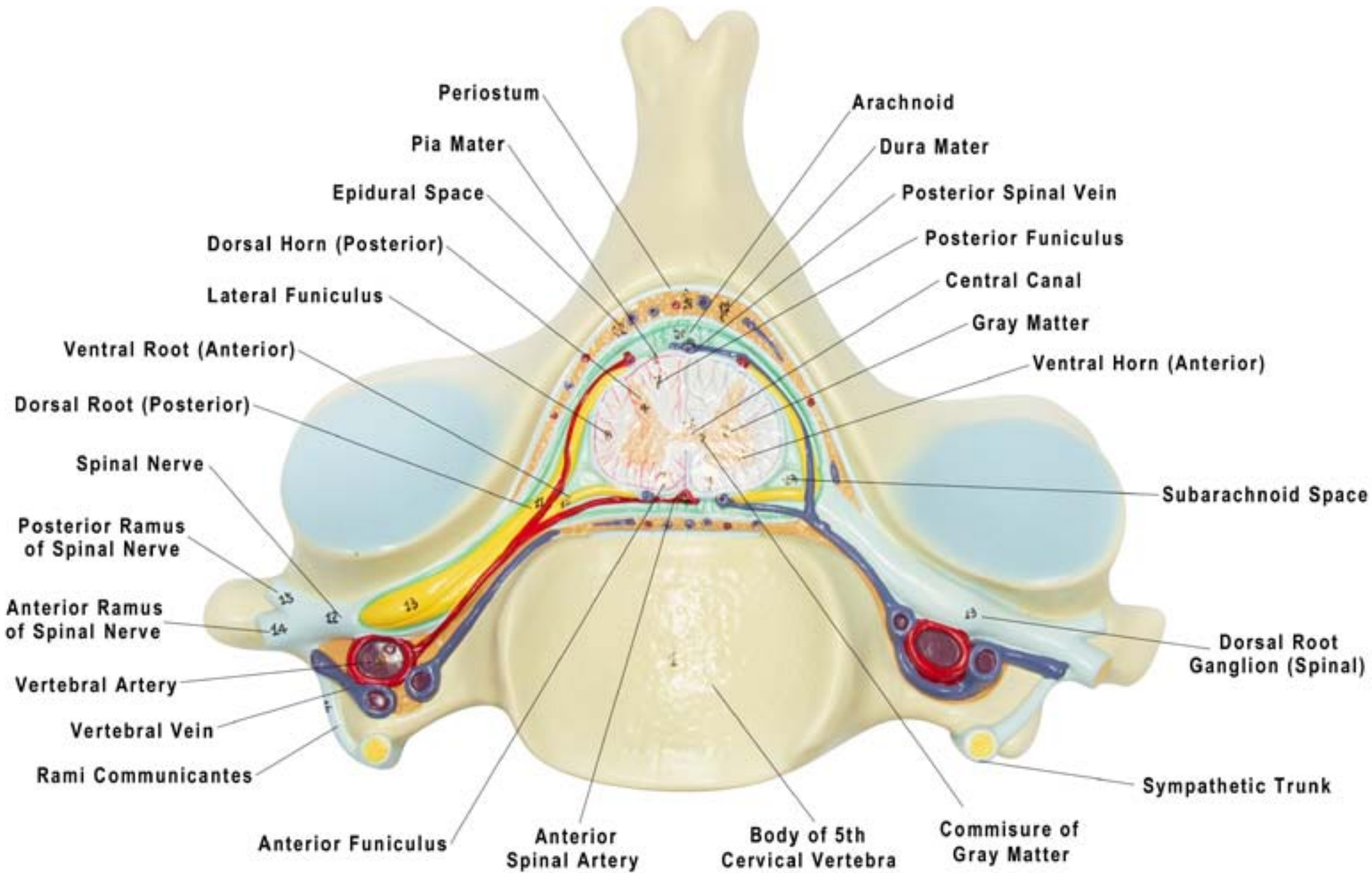

1. Body of 5th Cervical Vertebra
2. Gray Matter
3. Ventral Horn (Anterior Horn)
4. Dorsal Horn (Posterior Horn)
5. Commissure of Gray Matter
6. Central Canal
7. Posterior Funiculus
8. Lateral Funiculus
9. Anterior Funiculus
10. Ventral Root (Anterior Root)
11. Dorsal Root (Posterior Root)
12. Spinal Nerve
13. Dorsal Root Ganglion (Spinal Ganglion)
14. Anterior Ramus of Spinal Nerve
15. Posterior Ramus of Spinal Nerve
16. Rami Communicantes
17. Sympathetic Trunk
18. Periosteum
19. Dura Mater
20. Arachnoid
21. Pia Mater
22. Epidural Space
23. Subarachnoid Space
24. Vertebral Artery
25. Vertebral Vein
26. Anterior Spinal Artery
27. Posterior Spinal Vein

