**Axis Scientific Fibula Bone**

**A-105666 / A-105667**



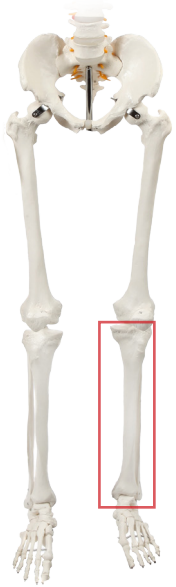

## Left Fibula



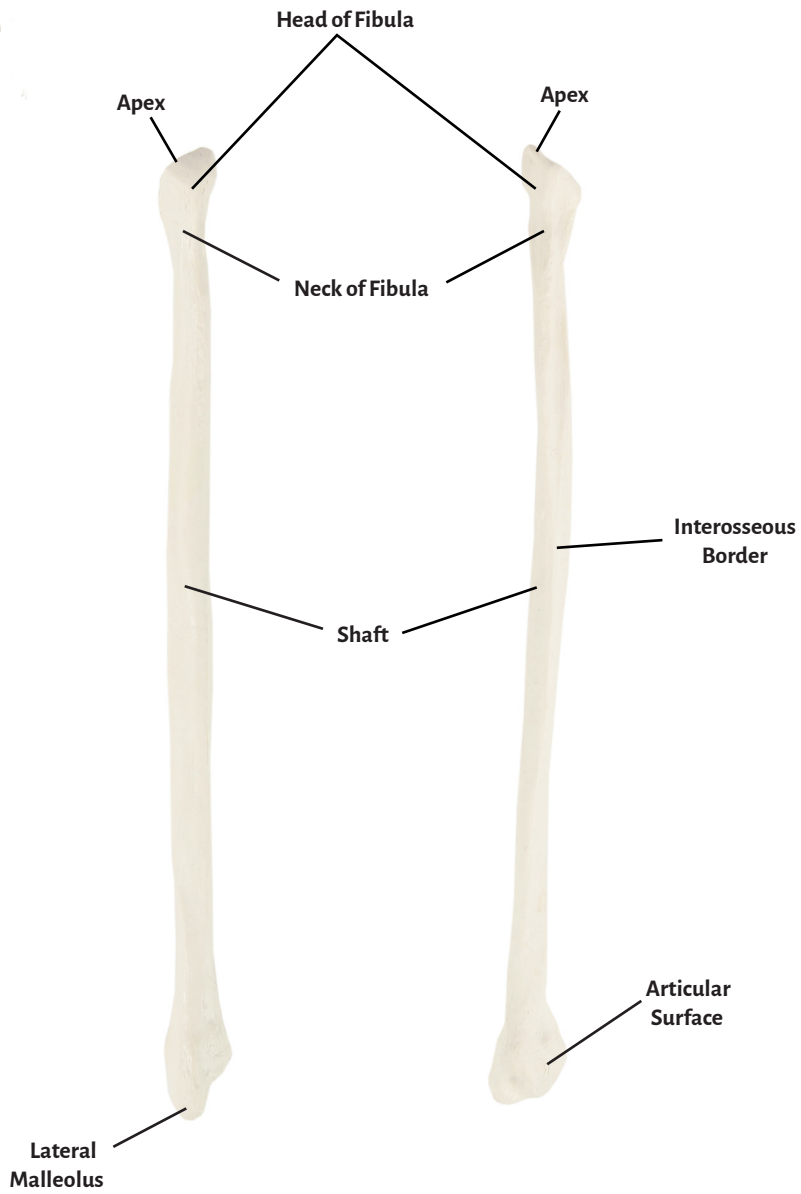

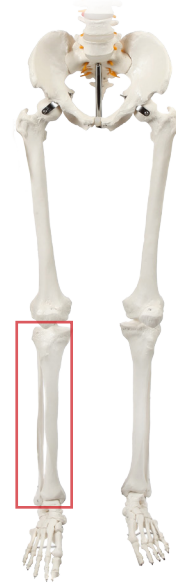

## Right Fibula





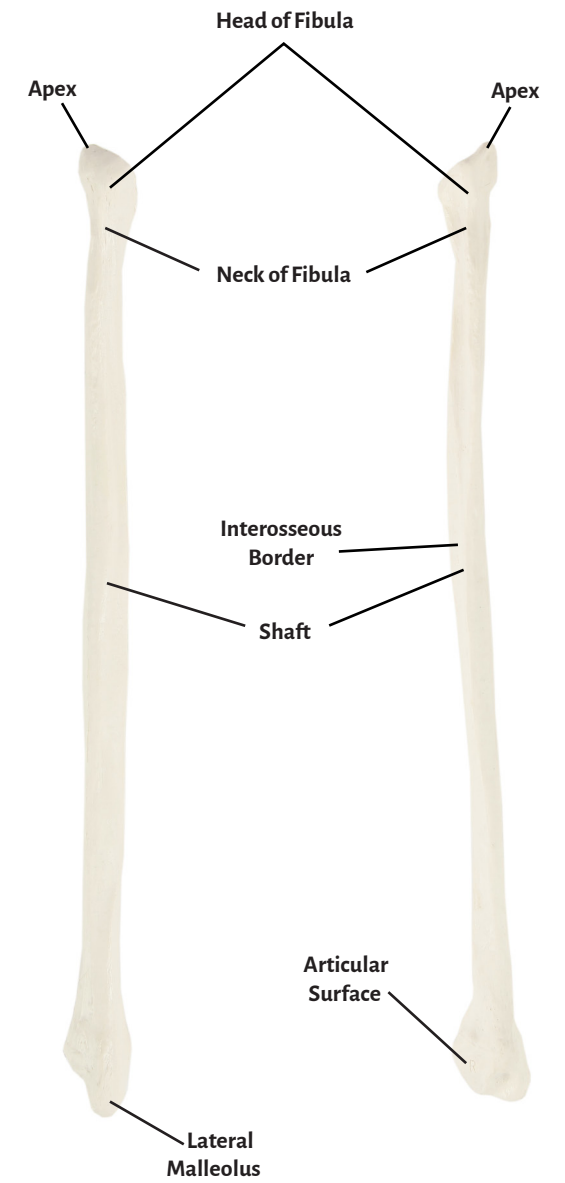

**Apex**

**Head of  
Fibula**

**Neck of  
Fibula**

**Shaft**

**Interosseous  
Border**

**Articular  
Surface**

**Lateral  
Malleolus**

