**Axis Scientific 7-Part Hand with Muscles, Ligaments, Nerves, & Arteries**

**A-105856**





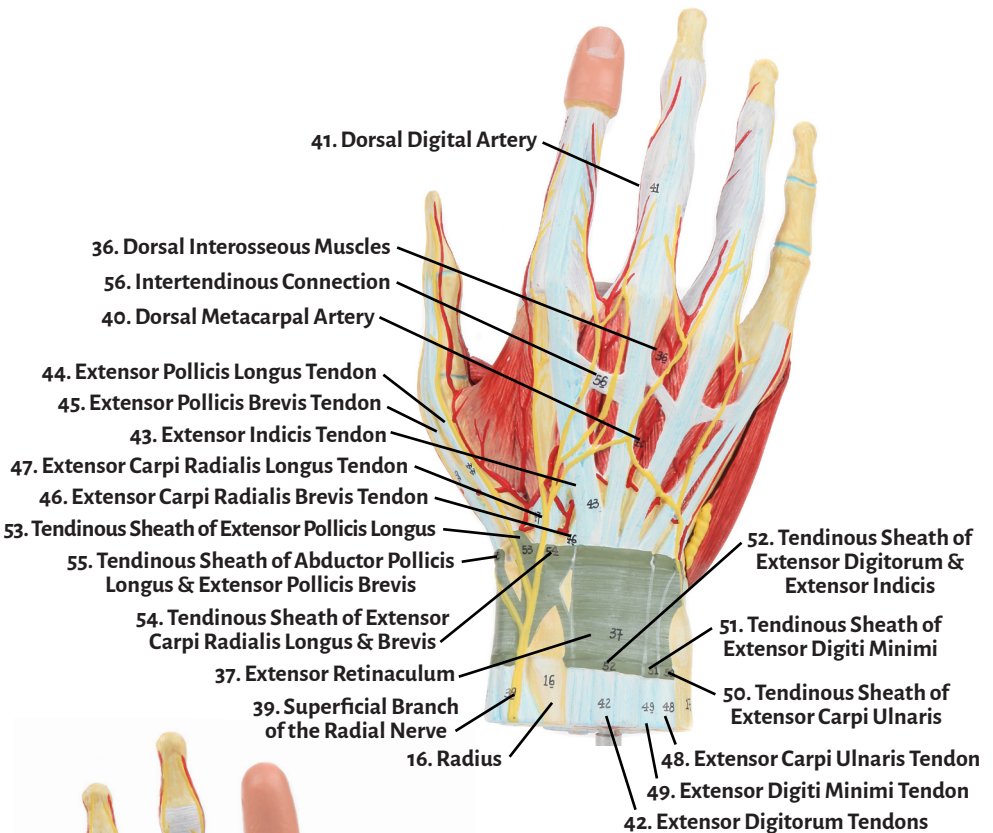

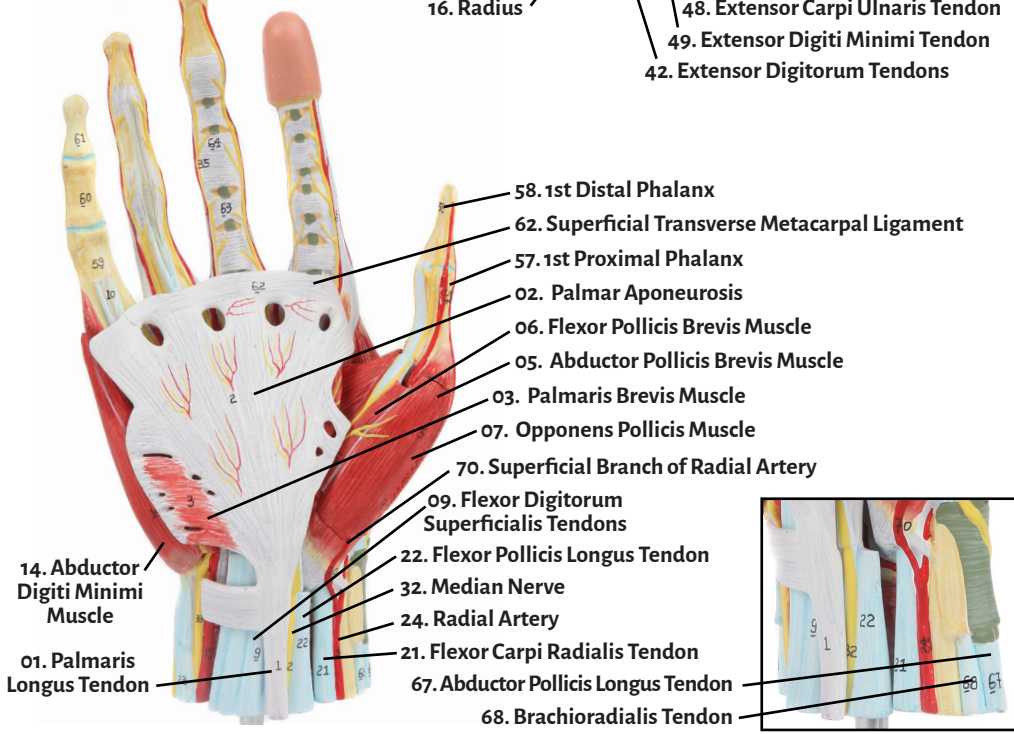

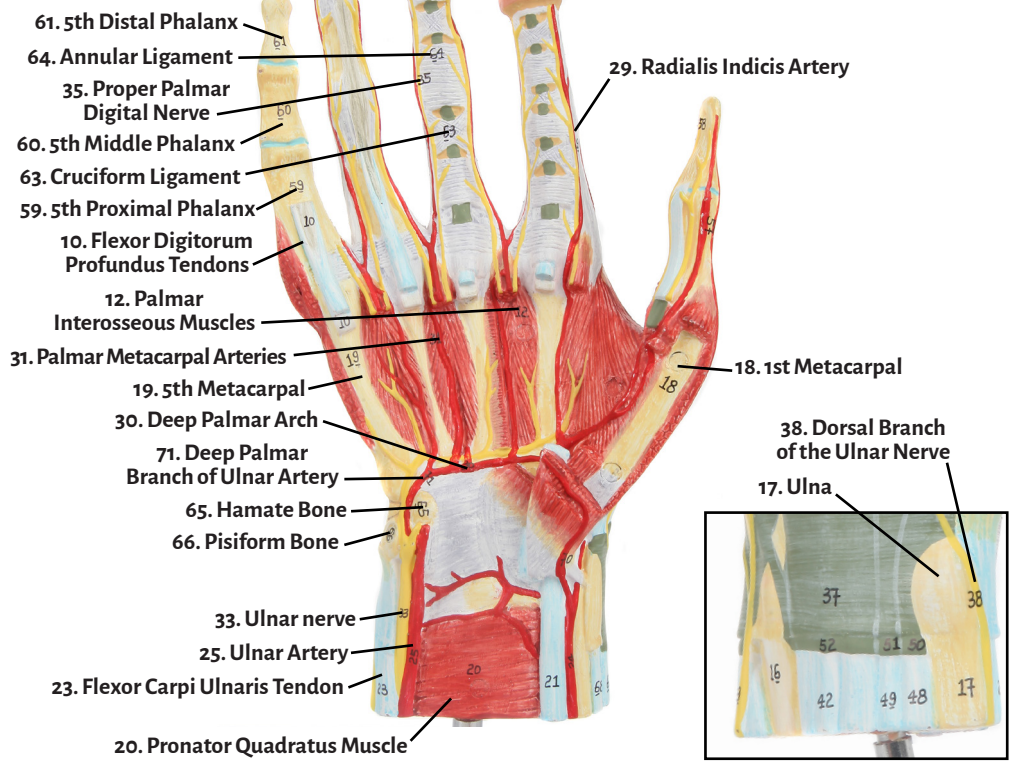

01. Palmaris Longus Tendon
02. Palmar Aponeurosis
03. Palmaris Brevis Muscle
04. Flexor Retinaculum
05. Abductor Pollicis Brevis Muscle
06. Flexor Pollicis Brevis Muscle
07. Opponens Pollicis Muscle
08. Adductor Pollicis Muscle
09. Flexor Digitorum Superficialis Tendons
10. Flexor Digitorum Profundus Tendons
11. Lumbrical Muscles
12. Palmar Interosseous Muscles
13. Flexor Digiti Minimi Brevis Muscle
14. Abductor Digiti Minimi Muscle
15. Opponens Digiti Minimi Muscle
16. Radius
17. Ulna
18. 1st Metacarpal
19. 5th Metacarpal
20. Pronator Quadratus Muscle
21. Flexor Carpi Radialis Tendon
22. Flexor Pollicis Longus Tendon
23. Flexor Carpi Ulnaris Tendon
24. Radial Artery
25. Ulnar Artery
26. Superficial Palmar Arch
27. Common Palmar Digital Artery
28. Proper Palmar Digital Artery
29. Radialis Indicis Artery
30. Deep Palmar Arch
31. Palmar Metacarpal Arteries
32. Median Nerve
33. Ulnar nerve
35. Proper Palmar Digital Nerve
36. Dorsal Interosseous Muscles
37. Extensor Retinaculum
38. Dorsal Branch of the Ulnar Nerve
39. Superficial Branch of the Radial Nerve
40. Dorsal Metacarpal Artery
41. Dorsal Digital Artery
42. Extensor Digitorum Tendons
43. Extensor Indicis Tendon
44. Extensor Pollicis Longus Tendon
45. Extensor Pollicis Brevis Tendon
46. Extensor Carpi Radialis Brevis Tendon
47. Extensor Carpi Radialis Longus Tendon
48. Extensor Carpi Ulnaris Tendon
49. Extensor Digiti Minimi Tendon
50. Tendinous Sheath of Extensor Carpi Ulnaris
51. Tendinous Sheath of Extensor Digiti Minimi
52. Tendinous Sheath of Extensor Digitorum & Extensor Indicis
53. Tendinous Sheath of Extensor Pollicis Longus
54. Tendinous Sheath of Extensor Carpi Radialis Longus & Brevis
55. Tendinous Sheath of Abductor Pollicis Longus & Extensor Pollicis Brevis
56. Intertendinous Connection
57. 1st Proximal Phalanx
58. 1st Distal Phalanx
59. 5th Proximal Phalanx
60. 5th Middle Phalanx
61. 5th Distal Phalanx
62. Superficial Transverse Metacarpal Ligament
63. Cruciform Ligament
64. Annular Ligament
65. Hamate Bone
66. Pisiform Bone
67. Abductor Pollicis Longus Tendon
68. Brachioradialis Tendon
70. Superficial Branch of Radial Artery
71. Deep Palmar Branch of Ulnar Artery

