Axis Scientific Sacrum

A-105869



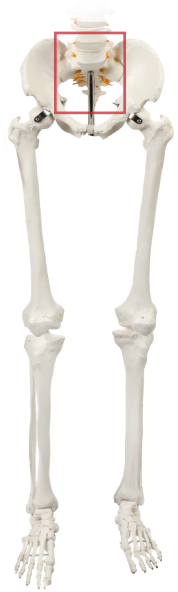

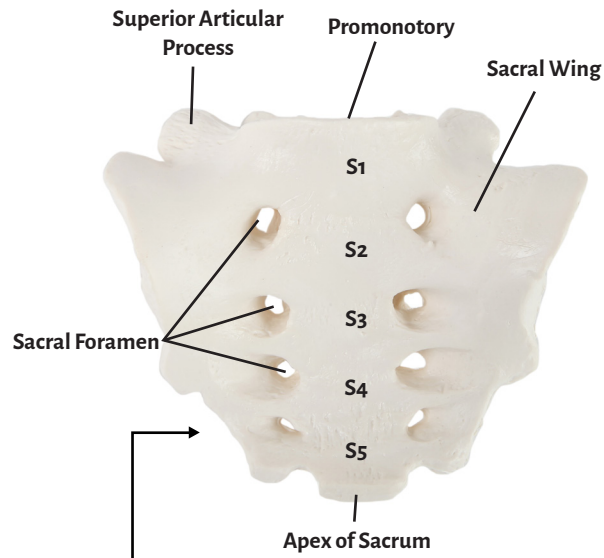

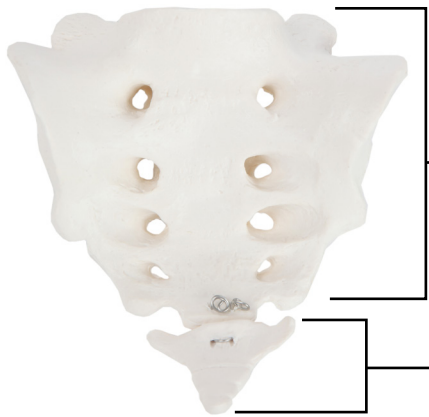

**Sacrum
(Anterior)**



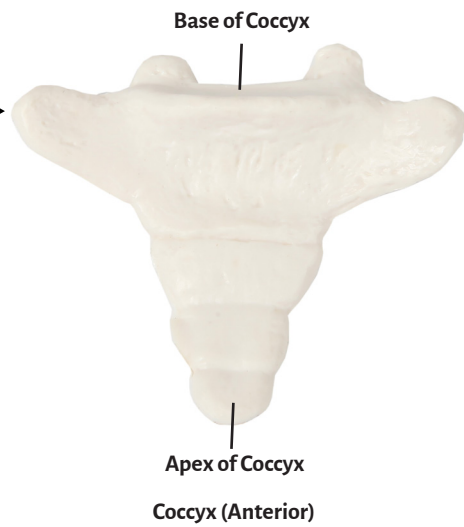

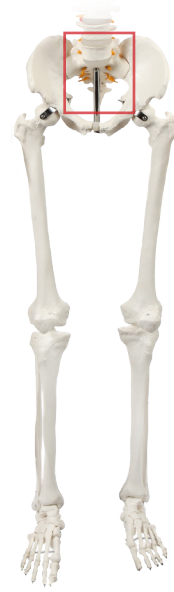

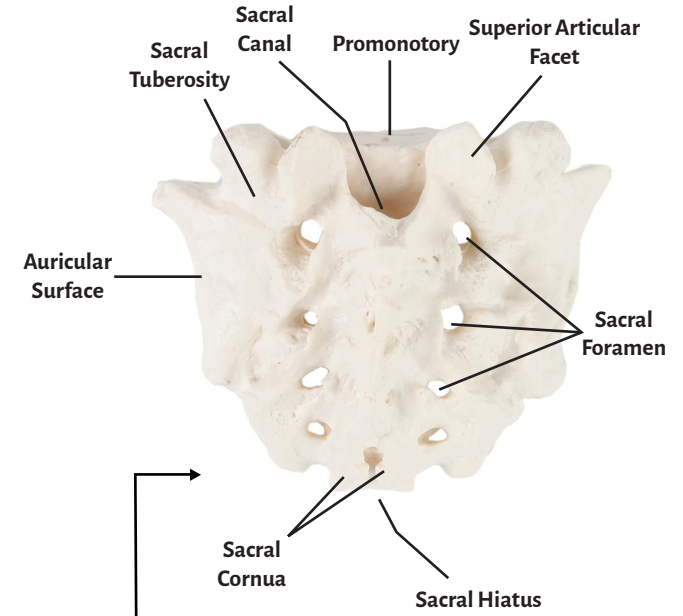

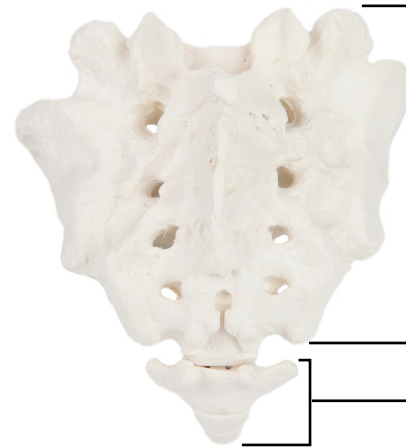

**Sacrum
(Posterior)**





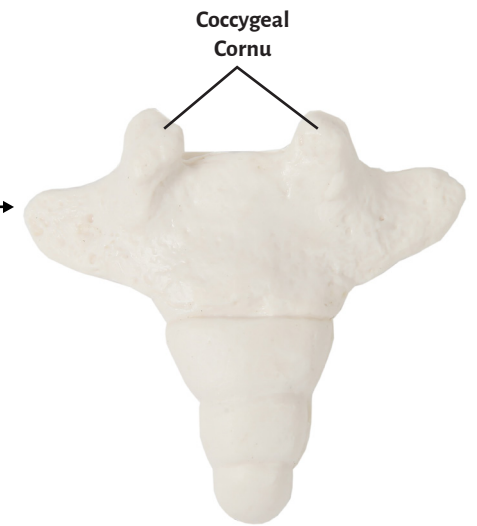

Promonotory

Sacral Tuberosity

Auricular Surface

Apex of Sacrum

Superior Articular Process

Coccygeal Cornu

Superior Articular Facet

Sacrum (Anterior)

Sacral Wing

Sacrum (Posterior)

Sacral Hiatus

Coccyx (Anterior)

Sacral Foramen

Coccyx (Posterior)

Sacral Cornua

Apex of Coccyx

Sacral Canal

Base of Coccyx

