



Axis Scientific 22-Part Osteopathic Natural Bone Human Skull

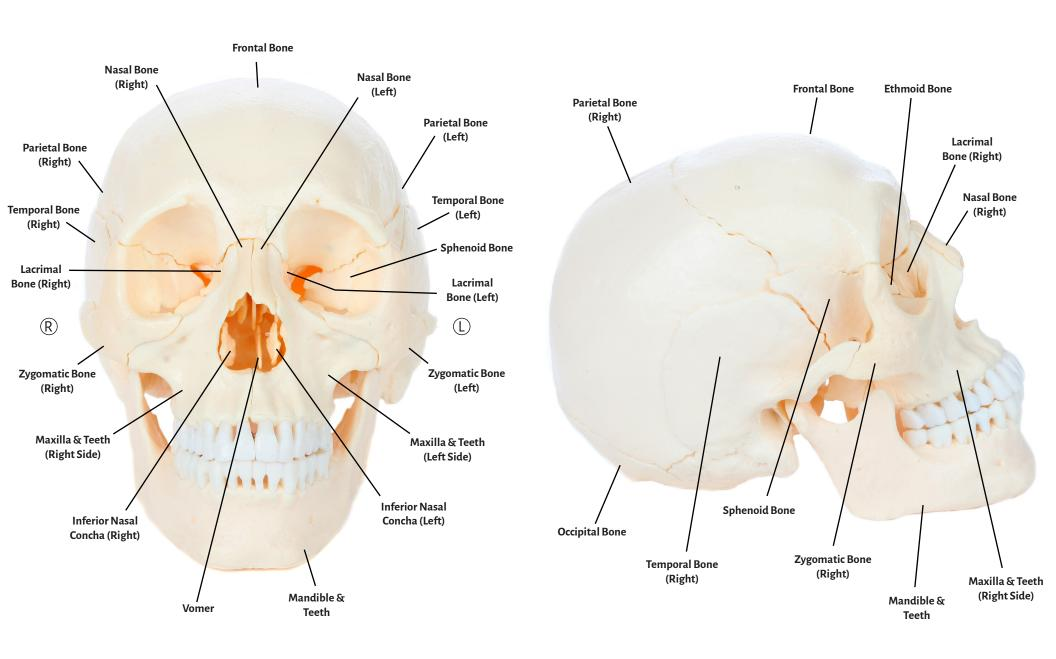

<u>Anterior View</u> <u>Lateral View</u>

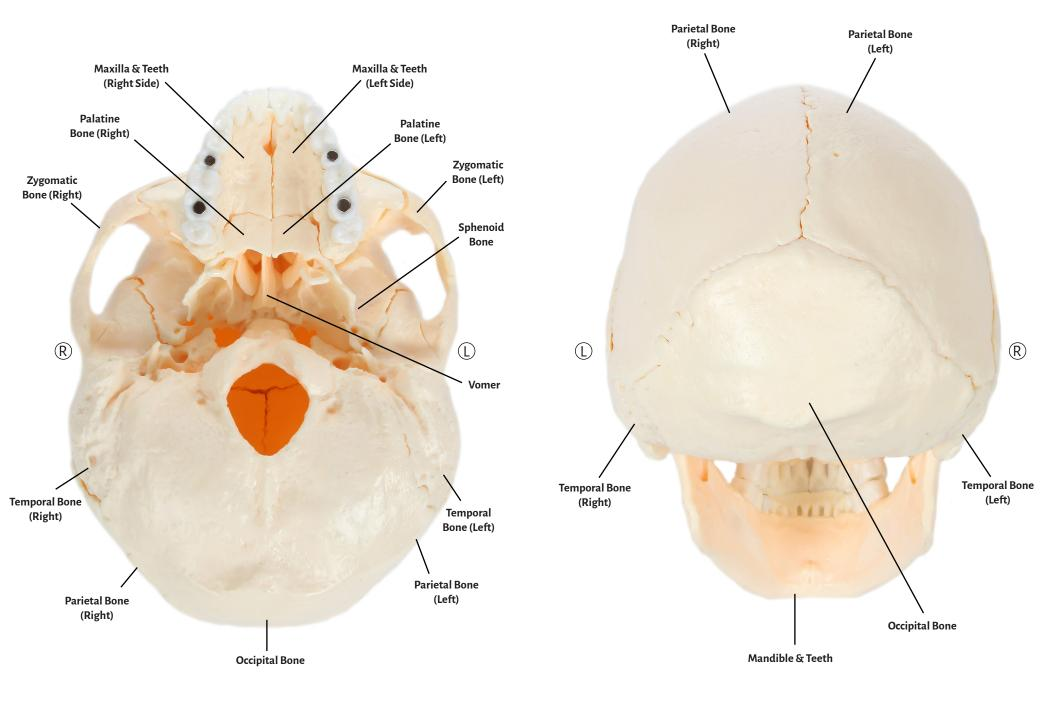

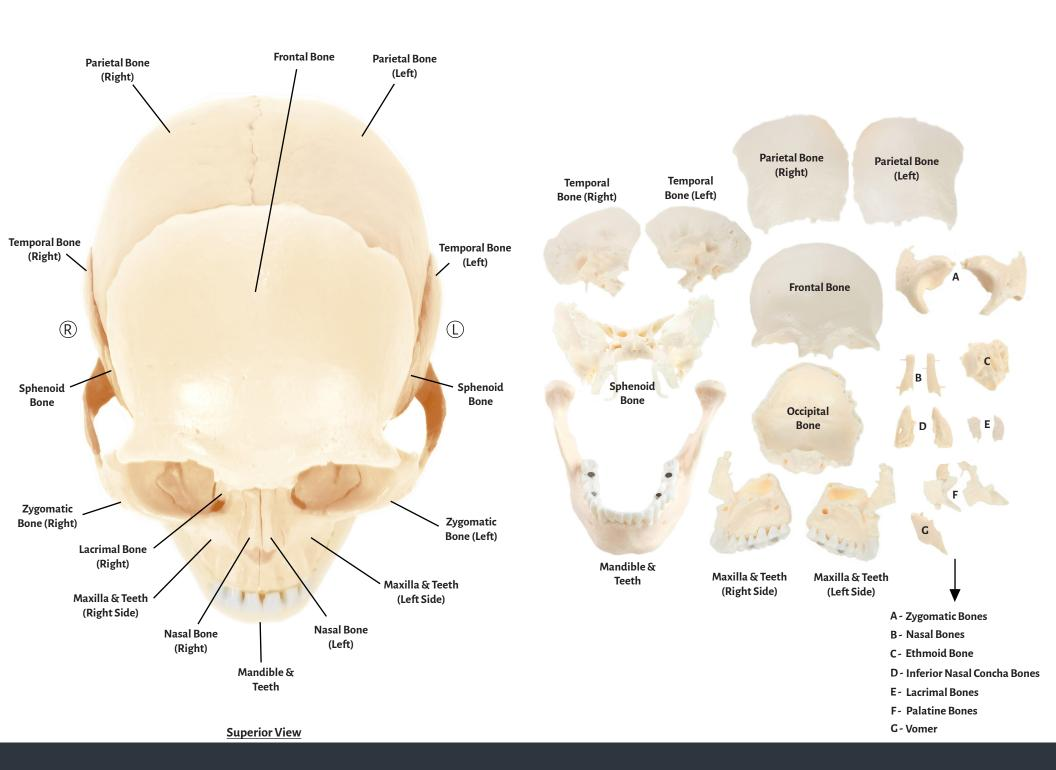



al Concha (Left)
a

Parietal Bone (Right) Inferio	or Nasal Concha (Right)
-------------------------------	------------------------	---

Occipital Bone	Maxilla & Teeth (Left Side)

Temporal Bone (Right)	Maxilla & Teeth (Right Side)

Temporal Bone (Left)	Lacrimal Bone	(Left)

Sphenoid Bone	Lacrimal Bone (Right)

Vomer	Nacal Rone (Left)

Dalatine Rone (Dight)	Nasal Rone (Dight)

Palatine Bone (Left)	Zygomatic Rone (Right)
Palatine Bone (Lett)	/vonmatic Bone (Rioni)

Ethmoid Bone Zygomatic Bone (Left)

