Axis Scientific Didactic Painted Skull with Cervical Vertebrae

A-106193



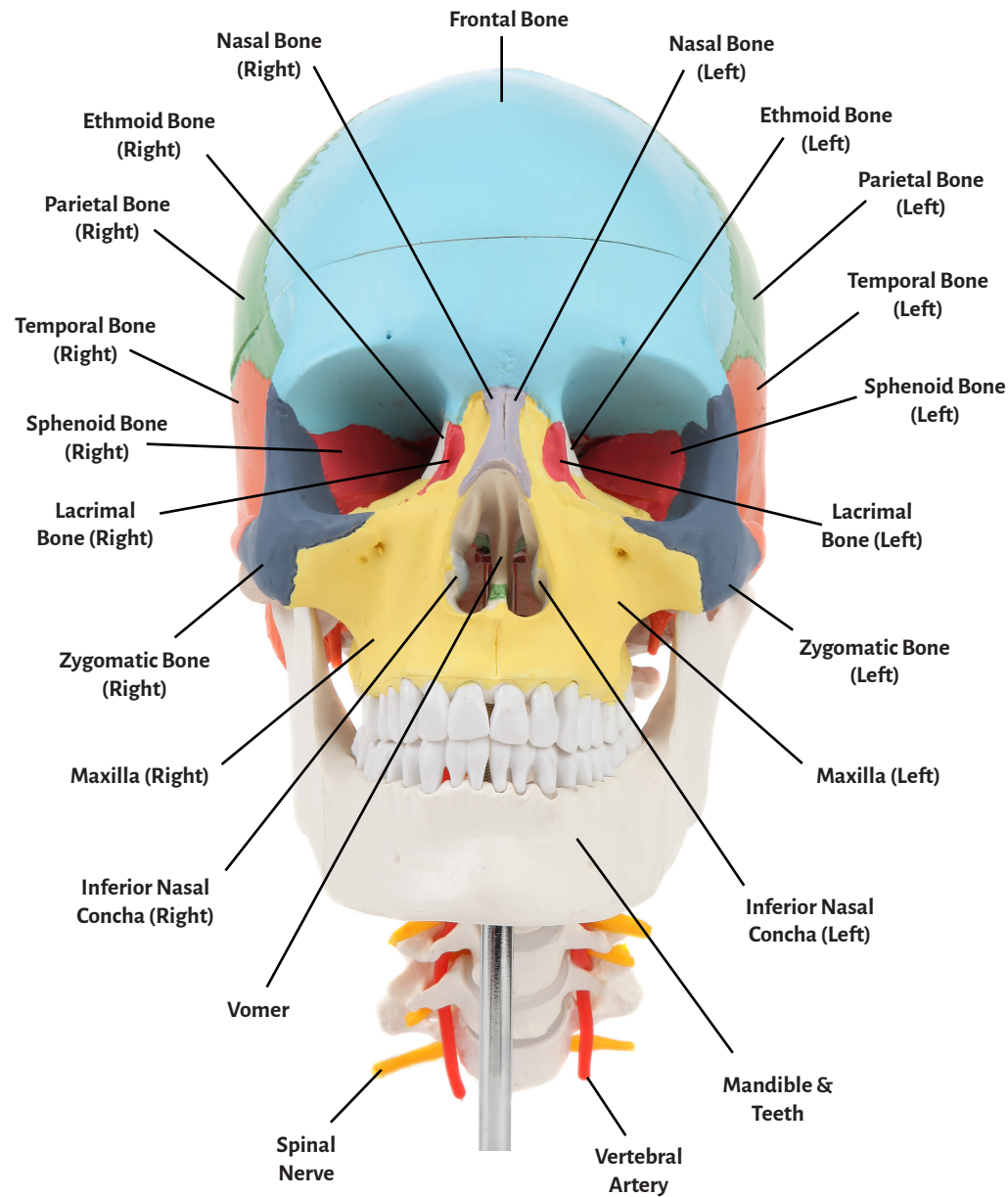

Anterior View

Ⓛ

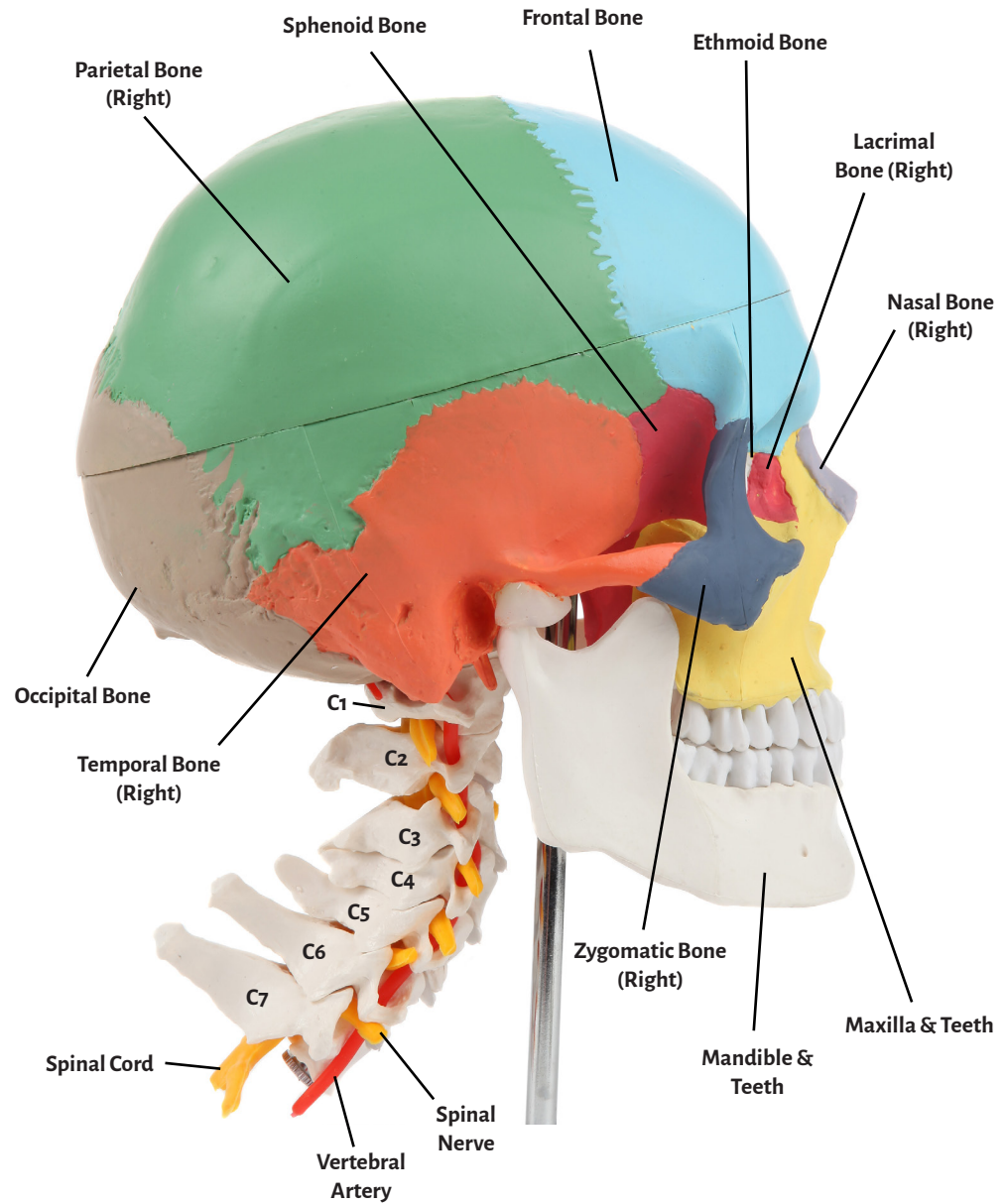

Lateral (Right) View

Ⓡ



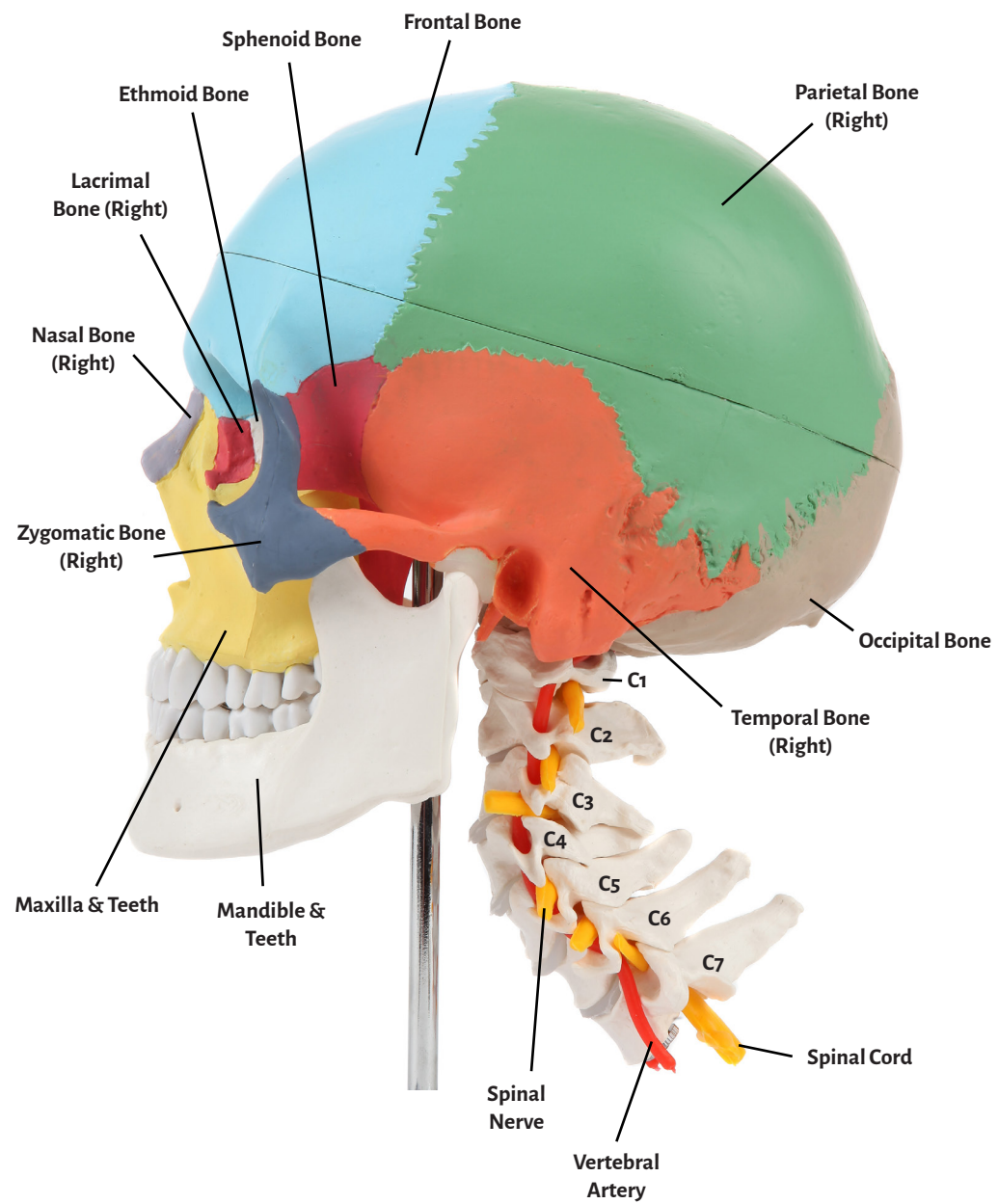

Lateral (Left) View



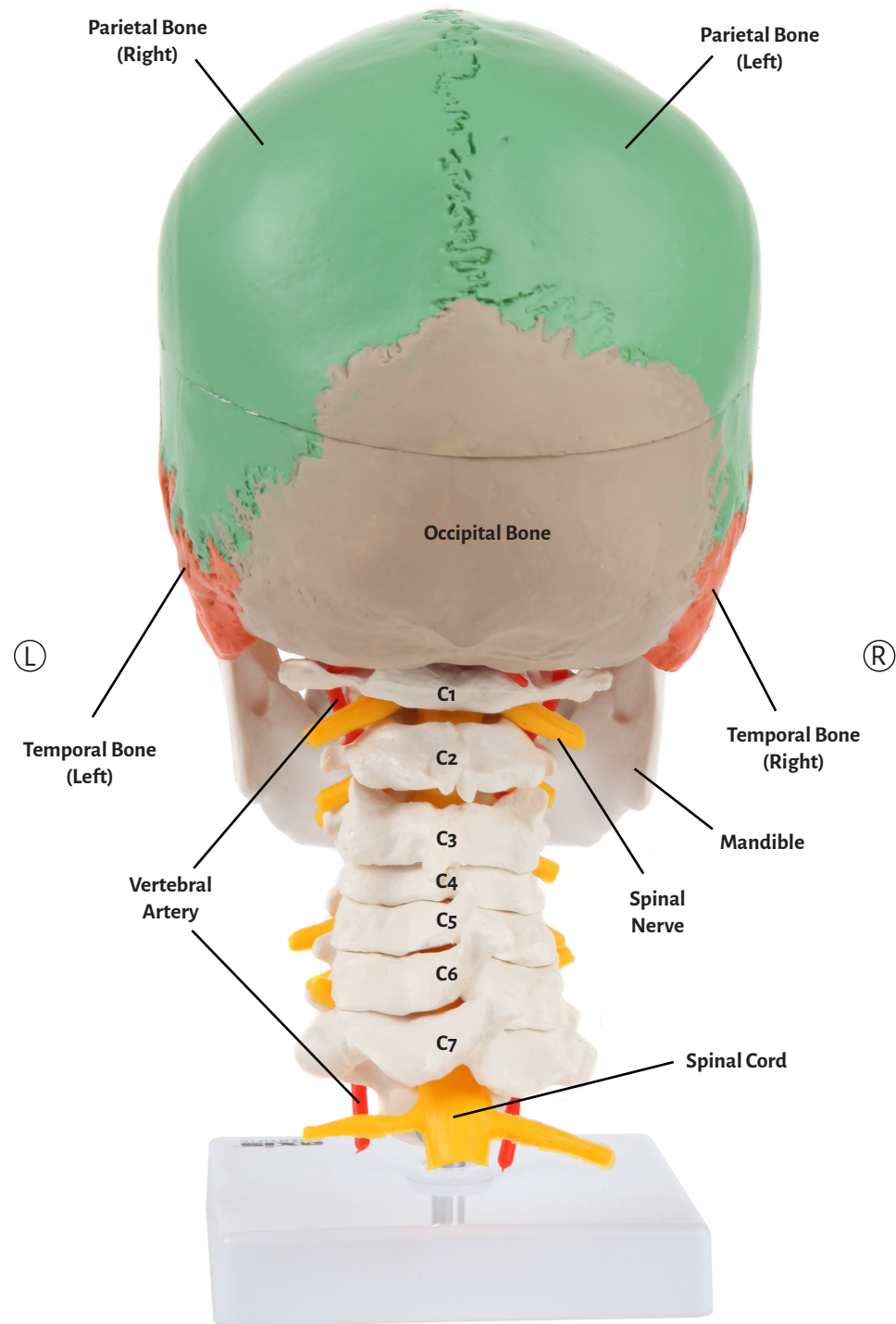

Posterior View



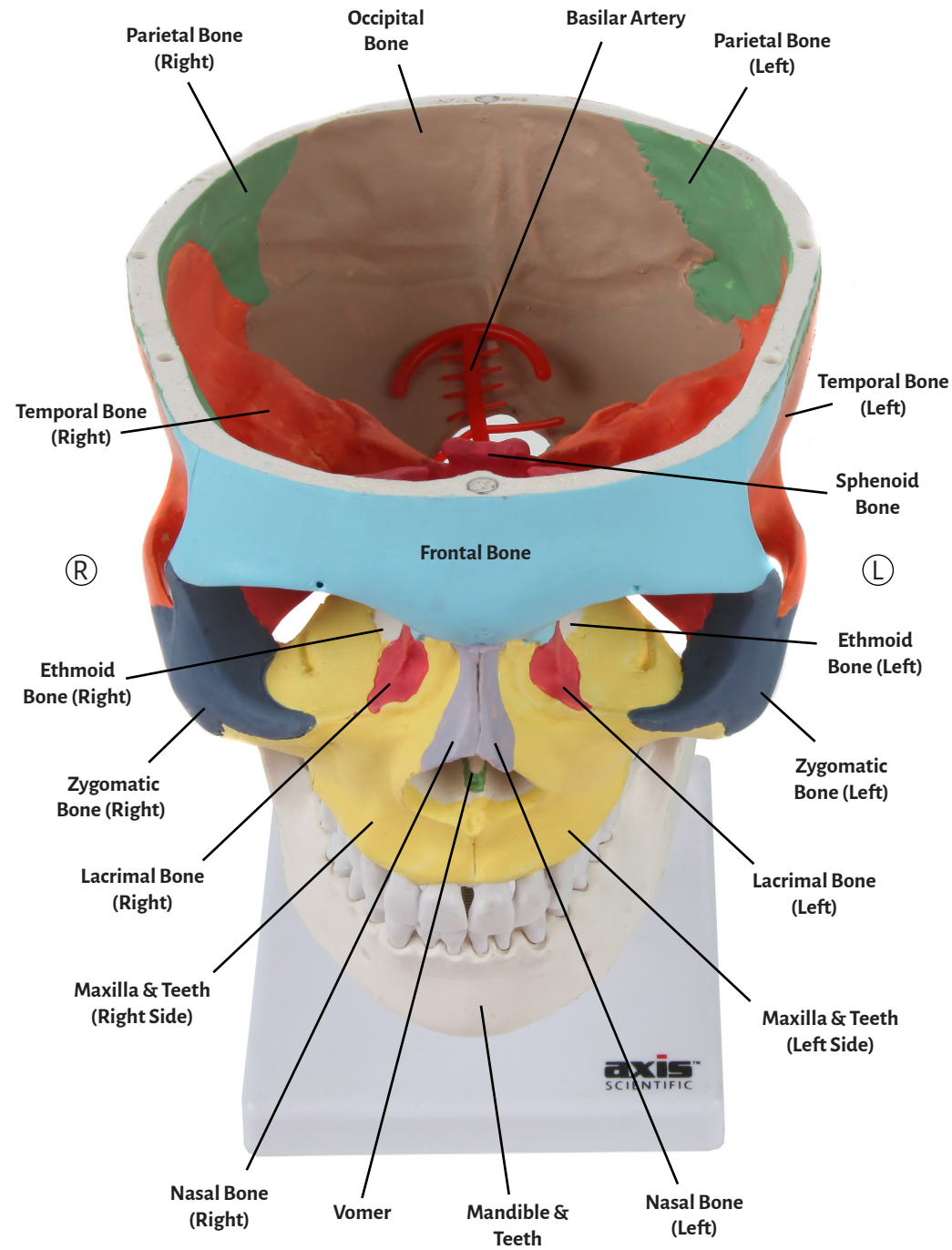

Open Superior View

Parietal Bone (Right)

Parietal Bone (Left)

Occipital Bone

Temporal Bone (Right)

Temporal Bone (Left)

Sphenoid Bone

Frontal Bone

Vomer

Palatine Bone (Right)

Palatine Bone (Left)

Ethmoid Bone

Basilar Artery

Spinal Nerve

Spinal Cord

Cervical Vertebrae (C1-C7)

Inferior Nasal Concha (Left)

Inferior Nasal Concha (Right)

Maxilla & Teeth

Lacrimal Bone (Right)

Lacrimal Bone (Left)

Mandible & Teeth

Nasal Bone (Right)

Nasal Bone (Left)

Zygomatic Bone (Right)

Zygomatic Bone (Left)

Vertebral Artery



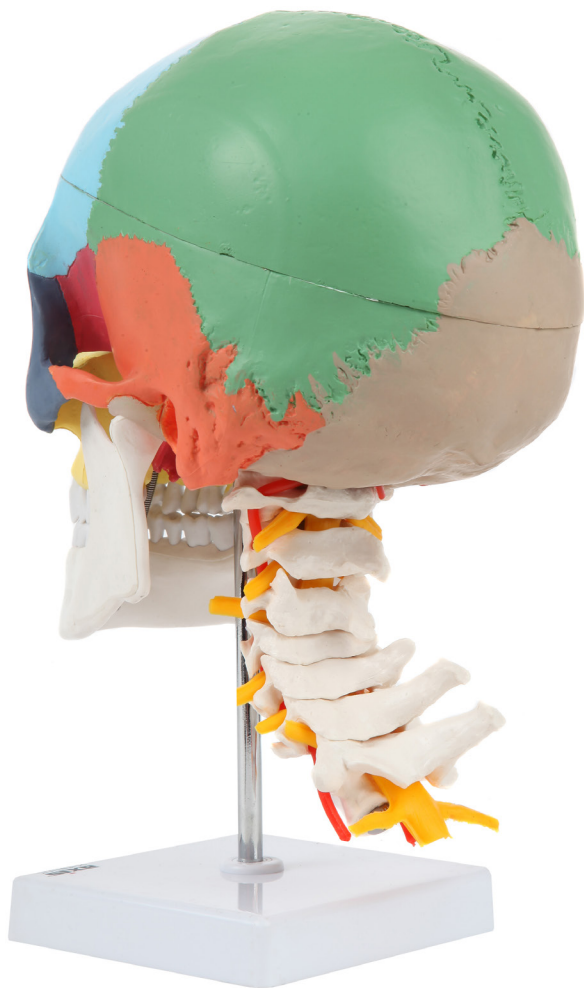

© 2018 AXIS SCIENTIFIC