Axis Scientific Larynx, Trachea & Bronchial Tree

A-106812



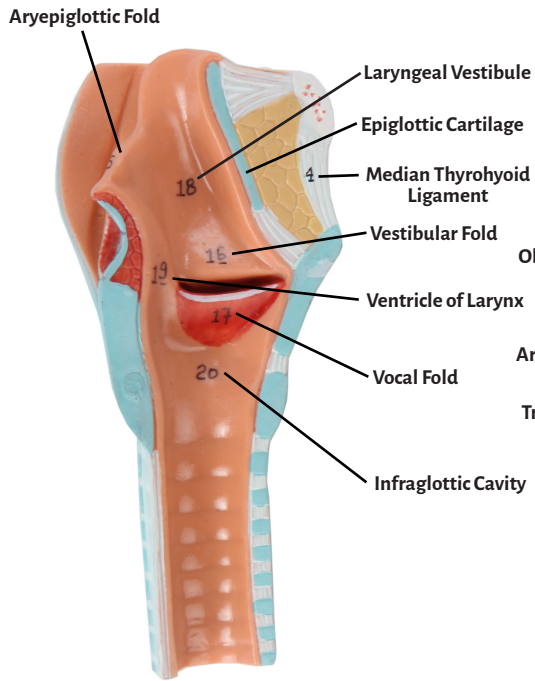

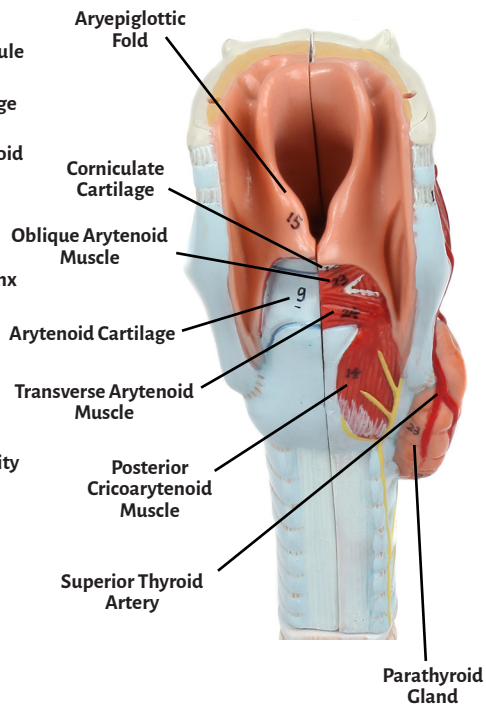

- Right Upper Lobar Bronchus**
1. Apical Segmental Bronchus
 2. Anterior Segmental Bronchus
 3. Posterior Segmental Bronchus
- Right Middle Lobar Bronchus**
4. Lateral Segmental Bronchus
 5. Medial Segmental Bronchus
- Right Lower Lobar Bronchus**
6. Superior Segmental Bronchus
 7. Medial Basal Segmental Bronchus
 8. Anterior Basal Segmental Bronchus
 9. Lateral Basal Segmental Bronchus
 10. Posterior Basal Segmental Bronchus

- Left Upper Lobar Bronchus**
1. & 2. Apicoposterior Segmental Bronchus
 3. Anterior Segmental Bronchus
 4. Superior Lingular Bronchus
 5. Inferior Lingular Bronchus
- Left Lower Lobar Bronchus**
6. Superior Segmental Bronchus
 7. Medial Basal Segmental Bronchus
 8. Anterior Basal Segmental Bronchus
 9. Lateral Basal Segmental Bronchus
 10. Posterior Basal Segmental Bronchus

Anterior View





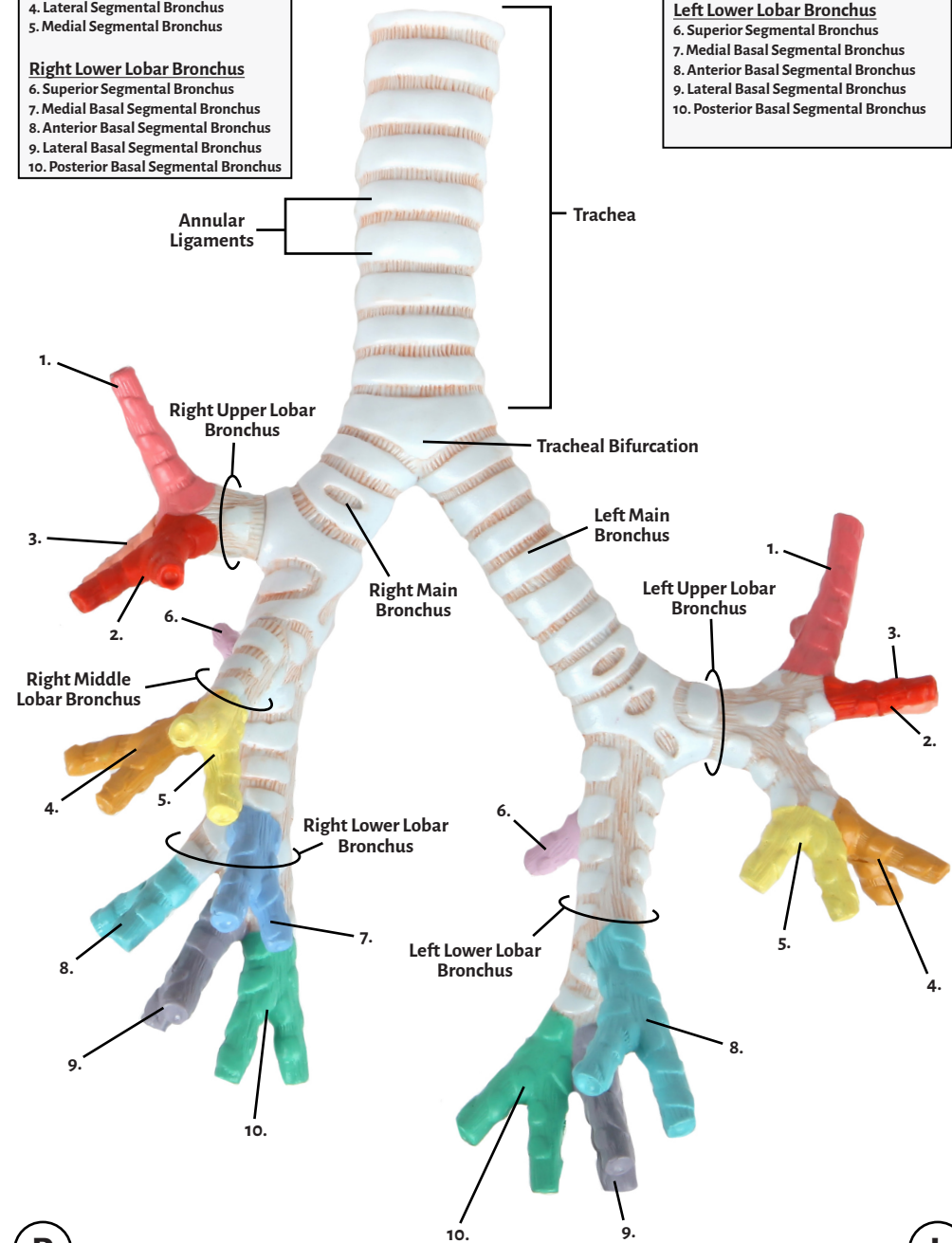

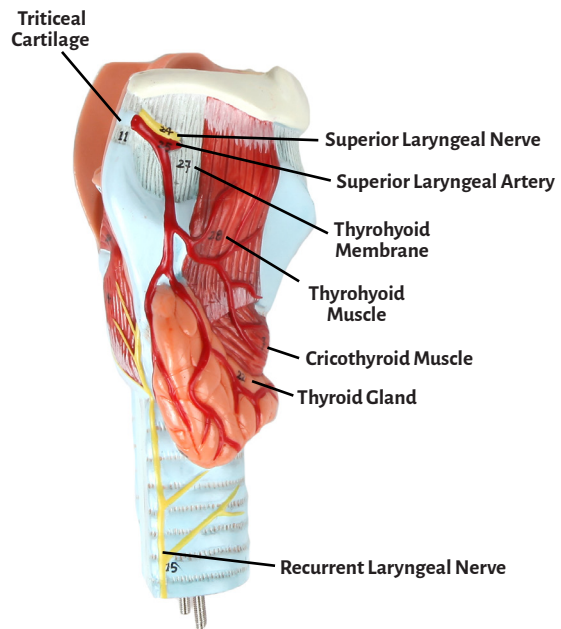

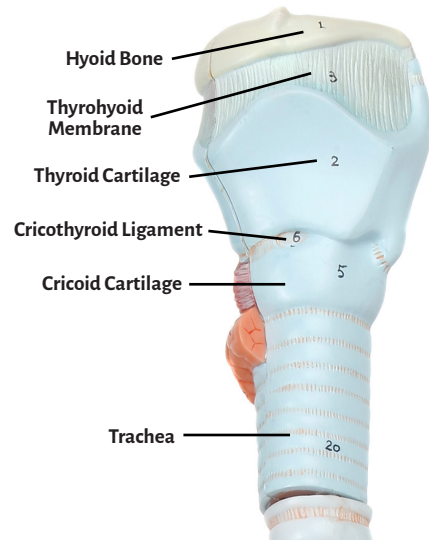

Aryepiglottic Fold
Annular Ligaments
Arytenoid Cartilage
Cricothyroid Muscle
Cricothyroid Ligament
Corniculate Cartilage
Cricoid Cartilage
Epiglottic Cartilage
Hyoid Bone
Infraglottic Cavity
Laryngeal Vestibule
Left Upper Lobar Bronchus
Left Main Bronchus
Left Lower Lobar Bronchus
Median Thyroid Ligament
Oblique Arytenoid Muscle
Posterior Cricoarytenoid Muscle
Parathyroid Gland

Right Lower Lobar Bronchus
Right Upper Lobar Bronchus
Right Middle Lobar Bronchus
Right Main Bronchus
Recurrent Laryngeal Nerve
Superior Laryngeal Artery
Superior Thyroid Artery
Superior Laryngeal Nerve
Thyrohyoid Membrane
Thyroid Cartilage
Transverse Arytenoid Muscle
Triticeal Cartilage
Thyrohyoid Muscle
Tracheal Bifurcation
Thyroid Gland
Trachea
Vestibular Fold
Ventricle of Larynx
Vocal Fold

Right Upper Lobar Bronchus

1. Apical Segmental Bronchus
2. Anterior Segmental Bronchus
3. Posterior Segmental Bronchus

Right Middle Lobar Bronchus

4. Lateral Segmental Bronchus
5. Medial Segmental Bronchus

Right Lower Lobar Bronchus

6. Superior Segmental Bronchus
7. Medial Basal Segmental Bronchus
8. Anterior Basal Segmental Bronchus
9. Lateral Basal Segmental Bronchus
10. Posterior Basal Segmental Bronchus

Left Upper Lobar Bronchus

1. & 2. Apicoposterior Segmental Bronchus
3. Anterior Segmental Bronchus
4. Superior Lingular Bronchus
5. Inferior Lingular Bronchus

Left Lower Lobar Bronchus

6. Superior Segmental Bronchus
7. Medial Basal Segmental Bronchus
8. Anterior Basal Segmental Bronchus
9. Lateral Basal Segmental Bronchus
10. Posterior Basal Segmental Bronchus

