Axis Scientific Knee Joint Section Model

A-108314





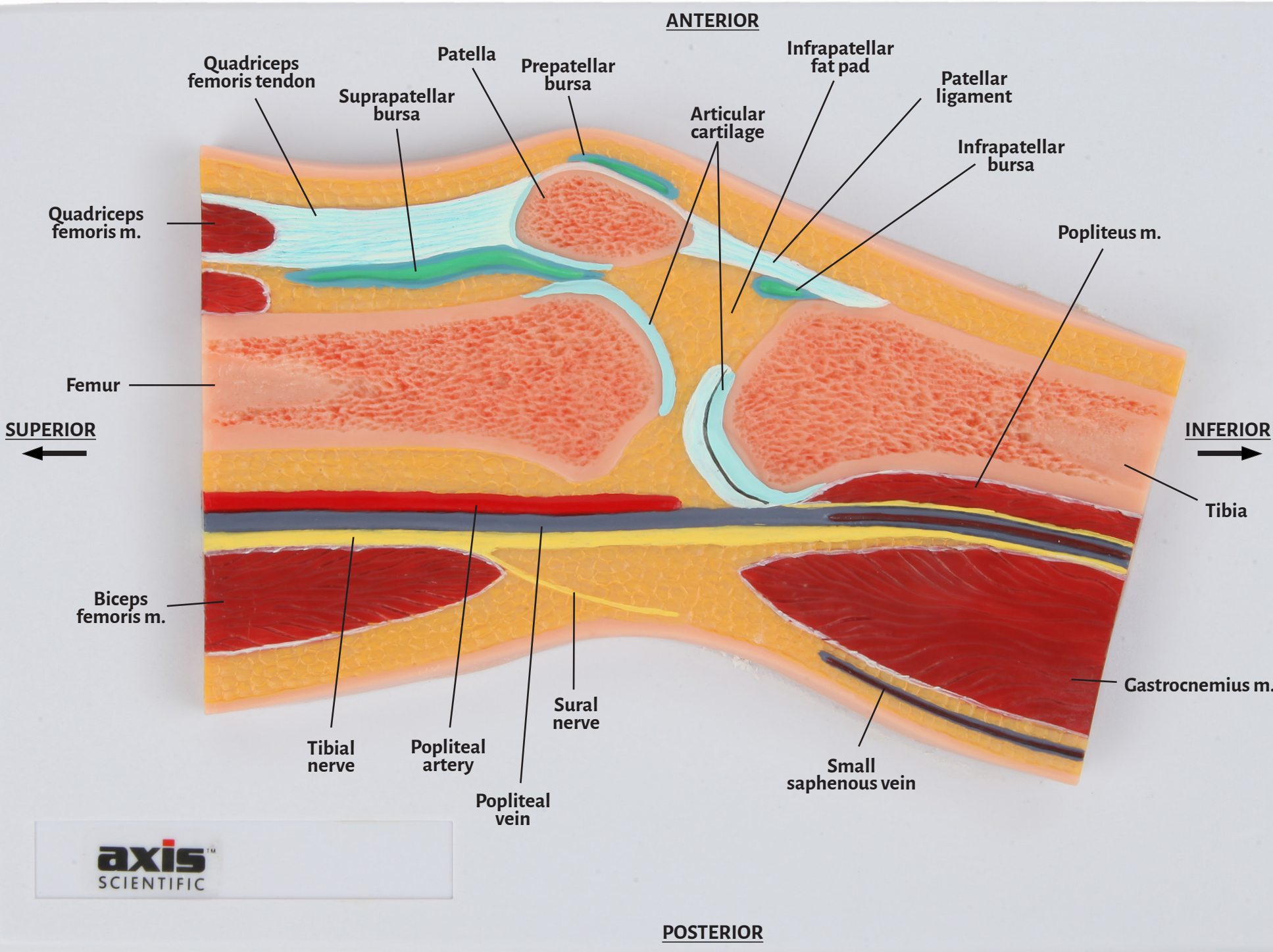

Articular cartilage

Biceps femoris m.

Femur

Gastrocnemius m.

Infrapatellar bursa

Infrapatellar fat pad

Patella

Patellar ligament

Prepatellar bursa

Popliteal artery

Popliteal vein

Popliteus m.

Quadriceps femoris m.

Quadriceps femoris tendon

Small saphenous vein

Suprapatellar bursa

Sural nerve

Tibia

Tibial nerve

