

Axis Scientific Skull with Muscle Origins and Insertions

A-108851

*Muscle Origins = RED
 *Muscle Insertions = BLUE

Anterior View



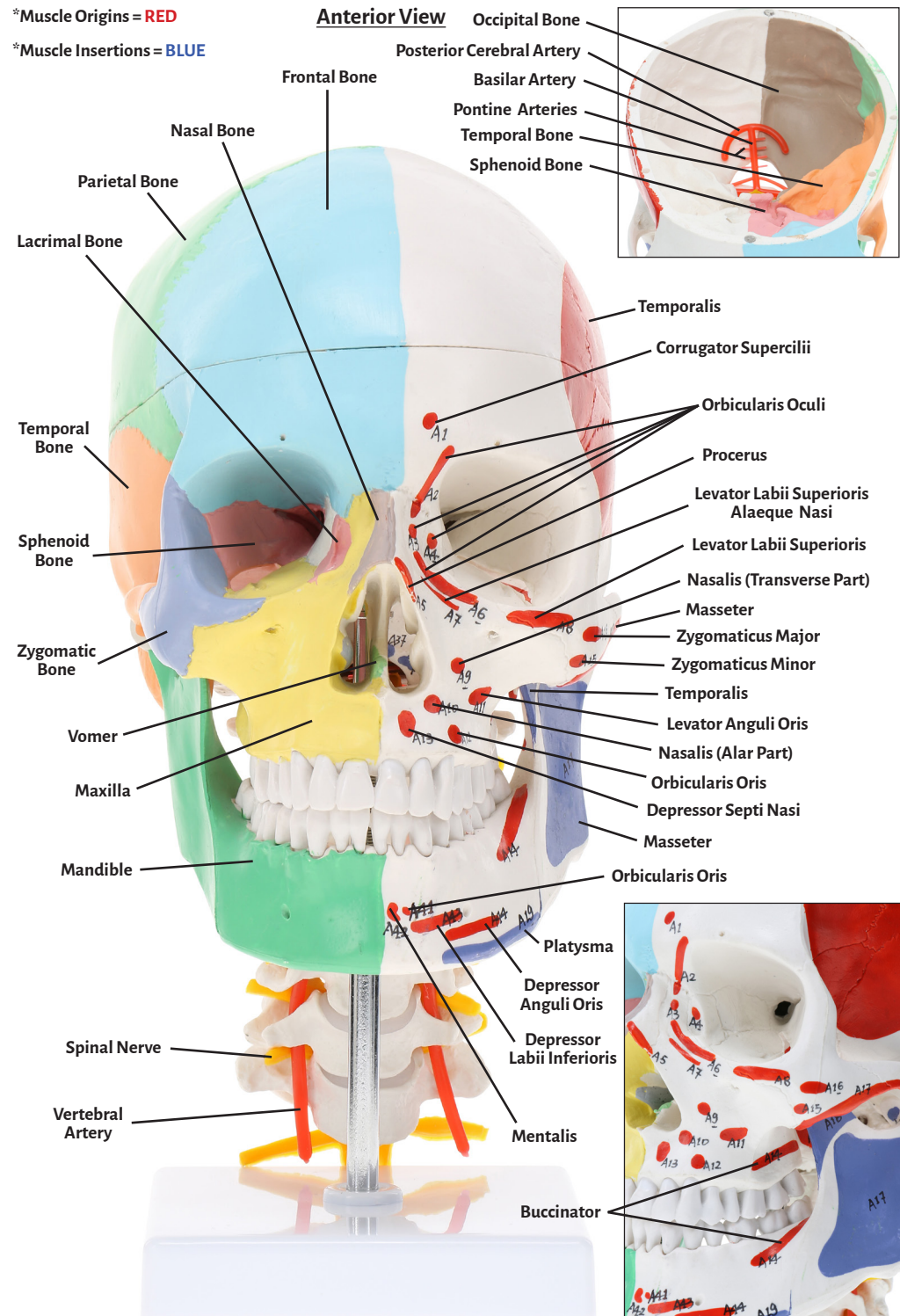

Posterior View



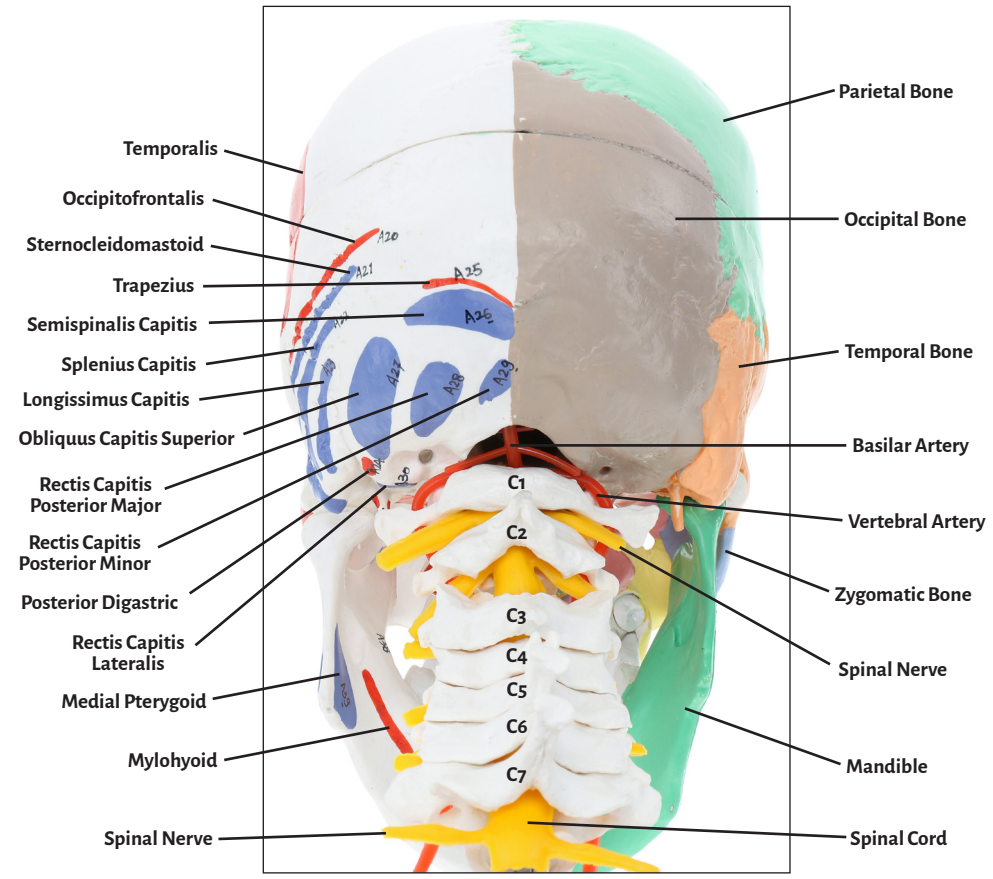

Inferior View





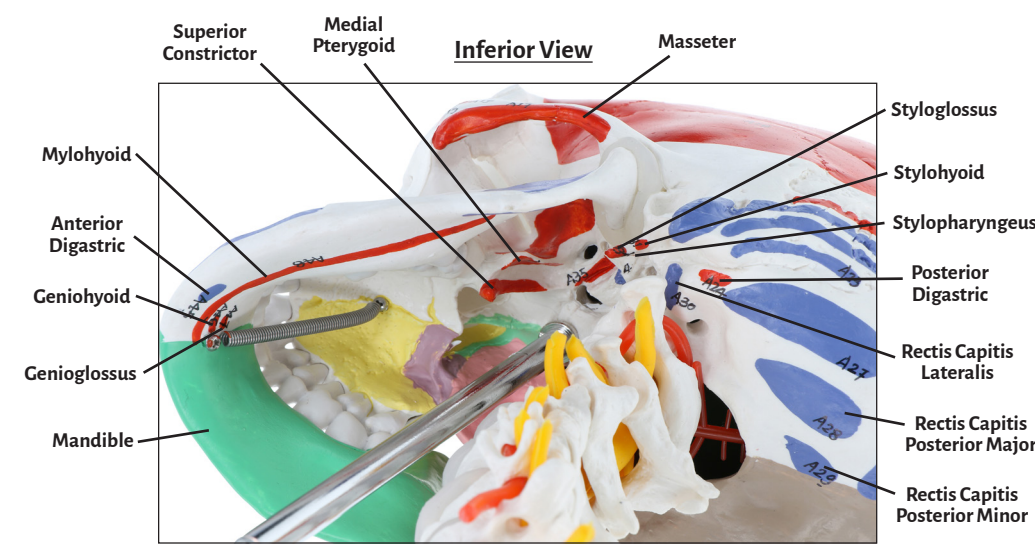

Frontal Bone	Corrugator Supercilii	Orbicularis Oculi
Lacrimal Bone	Depressor Septi Nasi	Obliquus Capitis Superior
Nasal Bone	Depressor Labii Inferioris	Posterior Digastric
Parietal Bone	Depressor Anguli Oris	Platysma
Sphenoid Bone	Geniohyoid	Procerus
Occipital Bone	Genioglossus	Sternocleidomastoid
Temporal Bone	Levator Labii Superioris	Semispinalis Capitis
Zygomatic Bone	Levator Labii Superioris Alaeque Nasi	Stylohyoid
Mandible	Levator Anguli Oris	Stylopharyngeus
Maxilla	Longissimus Capitis	Styloglossus
Vomer	Masseter	Trapezius
Basilar Artery	Mentalis	Temporalis
Pontine Arteries	Medial Pterygoid	Splenius Capitis
Posterior Cerebral Artery	Mylohyoid	Superior Constrictor
Vertebral Artery	Nasalis (Transverse Part)	Rectis Capitis Posterior Major
Spinal Cord	Nasalis (Alar Part)	Rectis Capitis Posterior Minor
Spinal Nerve	Occipitofrontalis	Rectis Capitis Lateralis
Anterior Digastric	Orbicularis Oris	Zygomatikus Major
Buccinator		Zygomatikus Minor

