Female Internal Genital Organ

A-111019



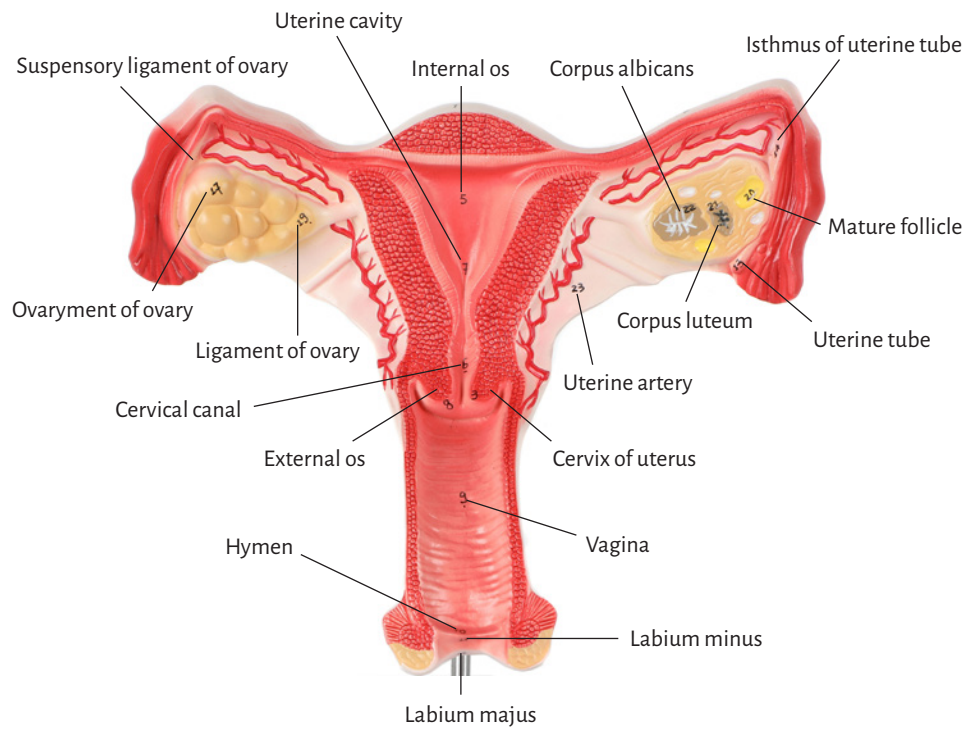

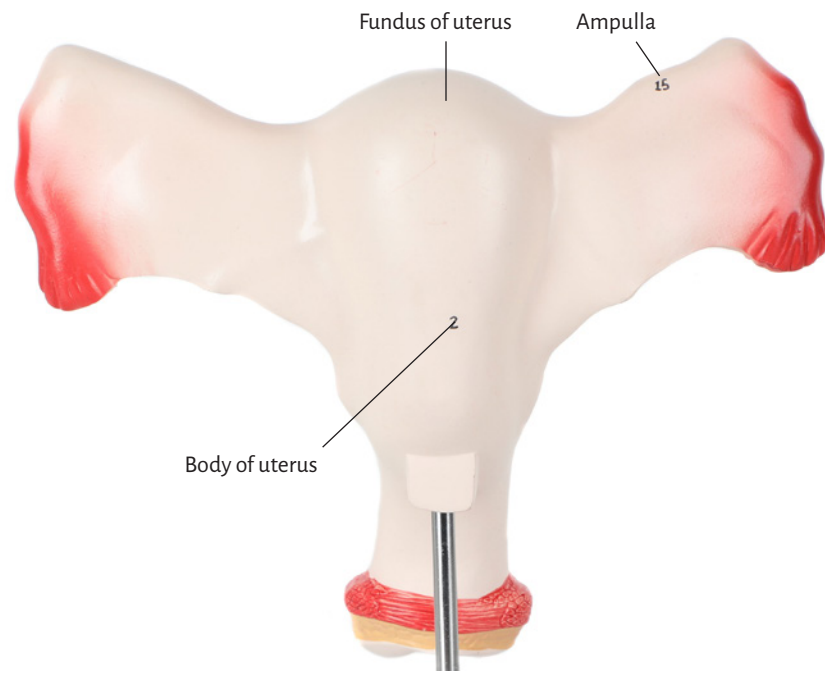

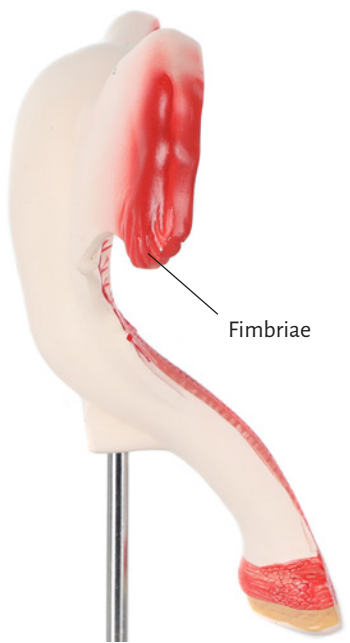

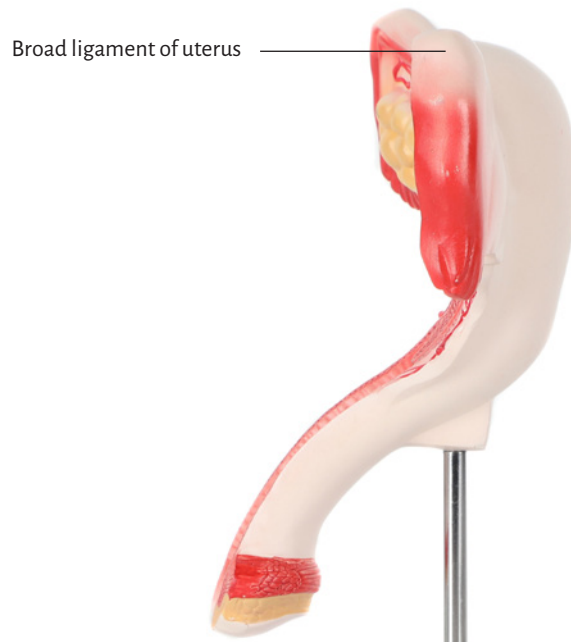

Fundus of uterus
Body of uterus
Cervix of uterus
Broad ligament of uterus
Uterine cavity
Cervical canal
Internal os
External os
Vagina
Hymen
Labium minus
Labium majus
Uterine tube
Isthmus of uterine tube
Ampulla
Fimbriae
Ovaryment of ovary
Suspensory ligament of ovary
Ligament of ovary
Mature follicle
Corpus luteum
Corpus albicans
Uterine artery